

FEATURED REVIEW ON LINE

# Adaptive Optics Retinal Imaging: Emerging Clinical Applications

Pooja Godara\*, Adam M. Dubis<sup>†</sup>, Austin Roorda<sup>‡</sup>, Jacque L. Duncan\*, and Joseph Carroll<sup>‡</sup>

## ABSTRACT

The human retina is a uniquely accessible tissue. Tools like scanning laser ophthalmoscopy and spectral domain-optical coherence tomography provide clinicians with remarkably clear pictures of the living retina. Although the anterior optics of the eye permit such non-invasive visualization of the retina and associated pathology, the same optics induce significant aberrations that obviate cellular-resolution imaging in most cases. Adaptive optics (AO) imaging systems use active optical elements to compensate for aberrations in the optical path between the object and the camera. When applied to the human eye, AO allows direct visualization of individual rod and cone photoreceptor cells, retinal pigment epithelium cells, and white blood cells. AO imaging has changed the way vision scientists and ophthalmologists see the retina, helping to clarify our understanding of retinal structure, function, and the etiology of various retinal pathologies. Here, we review some of the advances that were made possible with AO imaging of the human retina and discuss applications and future prospects for clinical imaging. (Optom Vis Sci 2010;87:930-941)

Key Words: imaging, adaptive optics, retina, pathology, photoreceptors

## Principles of Adaptive Optics

Numerous technical reviews of adaptive optics (AO) are available,<sup>1,2</sup> so, we briefly review the principle of AO as it applies to retinal imaging. AO retinal imaging systems have three principal components—a wavefront sensor, corrective element, and control system (Fig. 1). The wavefront sensor is used to measure the structure of the aberrations of the eye, with the Shack-Hartmann design being the most commonly used type. It consists of an array of lenslets, where each lenslet samples a local portion of the incident wavefront and focuses this light on a charge-coupled device. The displacement of any given spot from its intended position is directly related to the slope and amplitude of the wavefront in that portion of the pupil. The corrective element (the “adaptive” optical element) is used to compensate for these aberrations, most commonly by using a deformable mirror, which relies on a series of actuators to deflect the mirror surface. There are many types of

deformable mirrors in use in AO retinal imaging systems. Some systems now use multiple corrective elements, with one handling high amplitude low-order aberrations (i.e., defocus and astigmatism) and the second dealing with the higher-order aberrations.<sup>3-6</sup> The third main component, a software system, controls the interaction between the wavefront sensor and the corrective element(s). An active area of research is designing robust control algorithms that optimize speed, sensitivity, and precision of the wavefront correction.<sup>5,7,8</sup>

## Adaptive Optics Retinal Imaging Systems

AO by itself does not provide a retinal image, rather an AO subsystem must be incorporated into an existing imaging device. In recent years, AO has been successfully integrated with the three primary ophthalmic imaging devices [conventional fundus imaging, scanning laser ophthalmoscopy (SLO), and spectral domain-optical coherence tomography (SD-OCT)], with each offering different benefits. We briefly discuss below each of these applications of AO.

## Adaptive Optics Fundus Camera

About 15 years ago, the first AO fundus camera was developed in David Williams' laboratory at the University of Rochester. Us-

\*MD

<sup>†</sup>BA

<sup>‡</sup>PhD

Department of Ophthalmology (PG, JC), Department of Cell Biology, Neurobiology, and Anatomy, Medical College of Wisconsin, Milwaukee, Wisconsin (AMD, JC), School of Optometry, University of California, Berkeley, Berkeley, California (AR), Department of Ophthalmology, University of California San Francisco, San Francisco, California (JLD), and Department of Biophysics, Medical College of Wisconsin, Milwaukee, Wisconsin (JC).



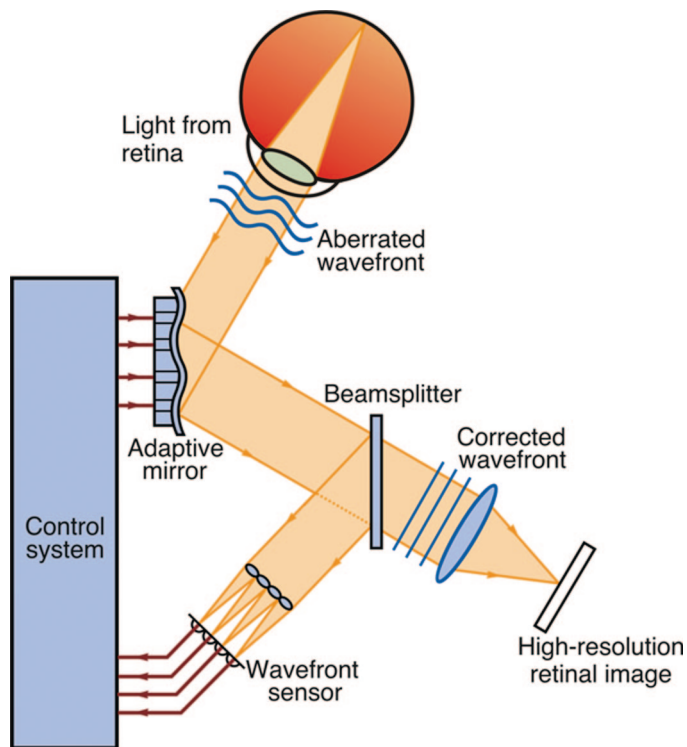

**FIGURE 1.**

Schematic of an AO retinal imaging system. A beam of light is shined into the eye, and a small amount is reflected back out of the eye and into the optical system. Reflected light is split between a wavefront sensor, which measures the aberrations, and the image capturing device. Information about the aberrations of the wavefront, as measured by the wavefront sensor, is processed by a control system. The control system sends a signal to an active optical component, causing a shape change, which minimizes the wavefront aberration. Modified with permission from *Opt Photon News*, 16, 36–42, 2005.<sup>100</sup>

ing a krypton arc flashlamp to illuminate the retina and a Xinetics deformable mirror to correct for ocular aberrations, this system has been used to examine features of the cone mosaic such as cone spacing,<sup>9,10</sup> cone directionality,<sup>11</sup> temporal fluctuations in cone reflectance,<sup>12</sup> and the locus of fixation.<sup>13</sup> Advantages of this design include the use of an incoherent light source (eliminating speckle) and brief imaging exposures (mitigating the impact of natural eye movements). A major disadvantage of this design was that images had to be collected one at a time, and the effective frame rate was limited by the recharge time of the flashlamp. This was remedied in a newer system developed at Indiana University, using a superluminescent diode for the imaging light source and a high-speed (167 frames per second) charge-coupled device to collect the retinal images.<sup>14</sup>

### Adaptive Optics Scanning Laser Ophthalmoscope

An SLO creates a retinal image over time by recording scattered light from a focused beam as it is scanned across the retina. By continuous scanning of the retina in a raster fashion, it is possible to sample large areas at a faster rate than conventional flash fundus imaging.<sup>15</sup> Confocality is a major advantage of adaptive optics scanning laser ophthalmoscopy (AOSLO); light not originating from the focal plane of the retina is excluded through the use of a

pinhole conjugate to the retinal focal plane, thus increasing the contrast of the final image. Lateral and axial resolution of the AOSLO can be modified by changing the pinhole size of the system. For example, when optimizing the confocal pinhole, the lateral and axial resolutions for a 6-mm pupil and a 600-nm light are 1.9  $\mu\text{m}$  and 33  $\mu\text{m}$ , respectively.<sup>16,17</sup> The confocal nature permits axial sectioning of the retina and visualization of different layers of the retina, such as the nerve fibers, blood vessels, and photoreceptors with a precision that is considerably enhanced by the AO component.<sup>18</sup> The applications of AOSLO are numerous and include high-resolution imaging, eye tracking, laser modulation for stimulus delivery, multichannel imaging, and stabilized stimulus delivery for psychophysics and electrophysiology. These applications have recently been reviewed by Roorda,<sup>17</sup> and thus are not reviewed extensively herein.

### Adaptive Optics Optical Coherence Tomography

OCT was first demonstrated as a retinal imaging tool in 1991,<sup>19</sup> and its use in ophthalmology has increased dramatically since that time. This was due to rapid commercialization of the first time domain system and more recently to the simultaneous deployment of spectral domain technology by a number of companies. Unlike SLO, the axial and lateral resolutions of OCT are decoupled. Axial resolution is limited theoretically by the coherence properties of the imaging light source, such that the broader the bandwidth of the light source is, the better the resolution. However, as the central wavelength is increased, significantly broader bandwidth is needed for the same axial OCT resolution as for shorter central wavelengths.<sup>20</sup> There is a tradeoff in that the human eye suffers from significant longitudinal chromatic aberration (different wavelengths focus at different planes), such that the full benefit of increasing the bandwidth of the imaging source is not realized without correction of longitudinal chromatic aberration.<sup>21,22</sup> Lateral resolution is limited by the focal spot size, which is significantly degraded because of the eye's aberrations. Here, AO can be used to compensate for the eye's monochromatic aberrations, thus improving the lateral resolution and sensitivity of the OCT system.<sup>23–25</sup> Such systems are capable of resolving individual photoreceptors in three dimensions.<sup>22,25–27</sup> Recently, 3-dimensional visualization of the nerve fiber layer, ganglion cells, and lamina cribrosa as well as the retinal pigment epithelium (RPE) mosaic and choriocapillaris was demonstrated using high-speed adaptive optics optical coherence tomography (AO-OCT; 120,000 scans/second).<sup>28</sup> It should be noted that SD-OCT without AO has been shown to be able to acquire images of the peripheral cone photoreceptor mosaic.<sup>29</sup> Imaging closer to the foveal center was made possible with extremely high scan rates (300,000 A-scans/sec), which minimizes image distortion caused by intrascan retinal motion.<sup>30</sup>

### Applications

Although AO retinal imaging started with vision science applications, these have translated into clinical applications that are rapidly expanding. Before discussing the clinical future of AO, it is

worth revisiting some of the breakthroughs in vision science that were achieved by the use of AO technology.

### **Imaging the Cone Photoreceptor Mosaic**

Owing to their unique waveguiding properties, cone photoreceptors served as relatively easy targets for initial imaging applications and have remained so. Despite being the focus of many groups over the years, there remains much to learn about the imaging properties of cones. The first images of the cone mosaic obtained with AO were published in 1996, using a conventional fundus camera equipped with AO,<sup>10</sup> whereas the first AO-SLO images of the cone mosaic were published in 2002.<sup>15</sup> Initial imaging efforts focused simply on analyzing the spatial density of the cone mosaic; however, other optical properties of the cones have been assessed with AO imaging. For example, researchers were also able to measure the directional tuning of individual cones, revealing that cones are not randomly aligned, but tightly clustered pointing toward the pupil center with little variability within an eye.<sup>11</sup> Multiple groups are beginning to establish normative data,<sup>31,32</sup> which is required when trying to measure and assess cone mosaic disruption in diseased eyes.

The first use of AO to address a fundamental biological question was made by Roorda and Williams.<sup>33</sup> Although the presence of three different cone types in the human retina was known [short- (S-), middle- (M-) and long-wavelength sensitive (L-)], their topographical arrangement was unclear. By combining retinal densitometry with AO imaging, Roorda and Williams<sup>33</sup> were able to infer the spectral identity of individual cone photoreceptors. Despite different relative numbers of L and M cones (L:M cone ratio), the two subjects imaged in this study had normal color vision.<sup>34,35</sup> Hofer et al.<sup>36</sup> studied several additional subjects with the same technique, which revealed even further variation in the ratio of L to M cones. Remarkably, despite the 40-fold variation in L:M cone ratio, all subjects demonstrated normal color discrimination.<sup>36</sup>

### **Functional Adaptive Optics Imaging**

Considerable effort is underway to uncover the physiological or optical origins of spatial and temporal variability in cone reflectance, because this may have diagnostic potential.<sup>14,37–39</sup> High-speed AO fundus cameras have been used to study the temporal dynamics of cone reflectance. The first studies on the topic looked at changes over the duration of a day.<sup>40</sup> Later groups demonstrated that fluctuations also take place on a much shorter time scale using different coherence length light sources.<sup>14,37</sup> A follow-up study showed that after exposure to a visible stimulus, a short coherence length imaging source reveals light-evoked oscillation signals in a large number of cones.<sup>38</sup> The application of light-evoked signal detection techniques for *in vivo* retinal imaging may prove useful for assessing the functional status of cones in normal and diseased retinas.<sup>41–43</sup> Observed changes in reflectivity may be caused by molecular changes within the cones that are due to phototransduction. Another hypothesis, based on data acquired using long coherence length light, suggests reflectance variation is based on cone outer segment (OS) length.<sup>39</sup> The hypothesis is that

the cone OS acts like a “biological interferometer,” allowing precise measurement of OS length *in vivo*, and that fluctuations in reflectivity are due to changes in OS length, related to disk shedding. This is an active area of research, and such an assay of cone function could prove highly useful in clinical applications.<sup>38,39</sup>

### **Rod Photoreceptor Imaging**

Although cones have proved relatively easy to image, rod photoreceptors have evaded routine detection. Rods have been shown to be less effective waveguides than cones.<sup>44–46</sup> This fact, combined with their small diameter (~2 μm),<sup>47</sup> likely accounts for the lack of widespread rod imaging. By using an AO fundus camera, successful imaging of the normal retina at 15 to 20 degrees from fixation demonstrated a continuous cone mosaic with numerous rods intermingled throughout the image.<sup>48</sup> Although this group used deconvolution to clarify cellular structures, they were also visible in unprocessed images. Using the same imaging system, the retina of a patient with rod monochromacy (a congenital vision disorder in which cone function is absent or severely diminished) was imaged, demonstrating a severely disrupted photoreceptor mosaic and visible cells whose size and density were typical of rod, not cone, photoreceptors.<sup>49</sup> There were intermittent gaps in the mosaic that were thought to be non-functional and structurally compromised cone photoreceptors. At this point, these are the few reported cases of rod photoreceptor imaging; however, because of their involvement in retinal diseases like retinitis pigmentosa, more robust techniques for imaging rods are needed.

### **Retinal Pigment Epithelium**

The RPE provides vital support to the photoreceptors and as such, RPE dysfunction has been implicated in many retinal diseases, including Leber congenital amaurosis, Stargardt disease, AMD, and Best macular dystrophy. Three different approaches using two AO modalities have been used to image the RPE mosaic in living human eyes. The RPE mosaic was first visualized in areas of retina that were devoid of photoreceptors<sup>50</sup> (see another example in Fig. 5). Several patients with retinal degenerative disorders showed cells consistent with histological literature values for RPE cell shape, size, and distribution in areas that showed loss of visual function with microperimetry. The RPE mosaic was first visualized in the normal retina by taking advantage of dual acquisition methods.<sup>51</sup> The information from the registration of the reflectance images, which contain high contrast images of the cone photoreceptors, was used to register frames of the low intrinsic autofluorescence of RPE cells. RPE cells were excited with 568 nm light and emission was detected over 40 nm centered around 624 nm. This study also looked at the repeatability of these measurements, by finding the same distribution of cells when imaging was repeated several weeks later. A third study used AO-OCT to visualize the RPE mosaic in normal eyes, though it was not possible to obtain these images in every eye examined.<sup>28</sup> Using this imaging technique, the RPE cell mosaic was identified and quantified by looking through *en face* slices of the retina. Cel-

lular components such as the RPE cell soma and nuclei were also identifiable.

### Retinal Vasculature

Because of its high-magnification, resolution, and real time visualization, it is possible to observe individual leukocytes moving through small blood vessels in the retina using an AOSLO (Fig. 2). Such images permit imaging of parafoveal capillary leukocyte movement and measurement of leukocyte velocity without contrast dyes.<sup>15</sup> Leukocyte velocity was measured directly from movie segments in which the leukocytes were clearly visible.<sup>52</sup> A follow-up study investigated the possible role of the cardiac cycle on capillary leukocyte velocity by directly measuring capillary leukocyte pulsatility.<sup>53</sup> Using the information encoded by the moving leukocytes, researchers used differential registration to enhance the motion contrast. In this process, the average intensity of the pixels at a given location is averaged and the standard deviation is calculated and displayed. Areas with motion will have a higher standard deviation, because of the reflectance changes with passing blood cells, whereas areas without motion will have lower standard deviations. By depicting these localized high and low standard deviation differences, even the finest blood vessels become apparent, and montaging several images together allows construction of a map of the retinal vasculature in the absence of contrast agents.<sup>54</sup> In this study, the parafoveal capillaries were clearly visible and were used to measure the size of the foveal avascular zone (FAZ). They found the average FAZ area was 0.323 mm<sup>2</sup>, with an average effective diameter of 633 μm, comparable to psychophysical and histological studies (Fig. 2).<sup>55,56</sup>



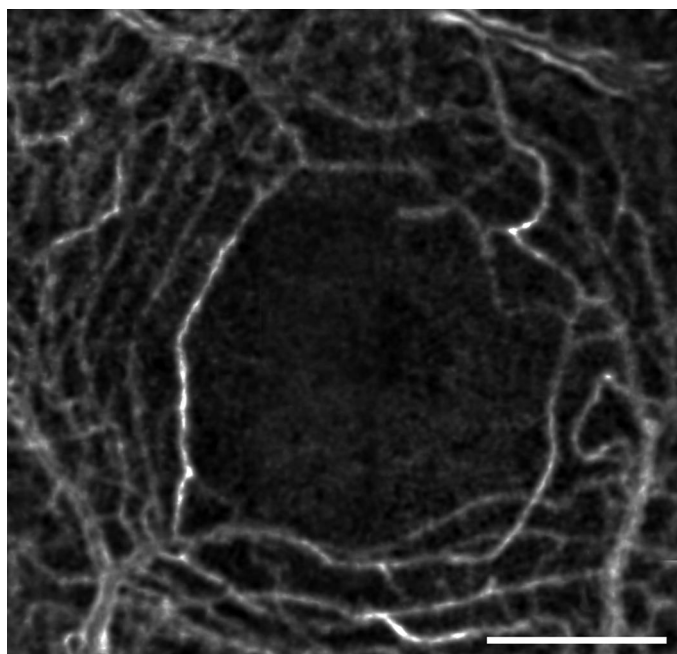

**FIGURE 2.**

Capillaries forming the edge of the FAZ in a normal eye. This image is generated by computing the motion contrast of a stabilized AOSLO video. Motion contrast images from several videos were stitched together to form this montage, showing the continuous rim of the FAZ as well as the surrounding capillary network. Scale bar is 1 degree.

### Clinical Retinal Imaging with Adaptive Optics

A number of clinical conditions have been examined using AO retinal imaging. We review some of these here, emphasizing those examples where important information about disease mechanism or novel insight into the cellular pathology of the condition was obtained.

### Congenital Color Vision Deficiencies

Just as there is genotypic and phenotypic variation in “normal” color vision, there is considerable variability among individuals with red-green and blue-yellow color vision deficiencies.<sup>57–61</sup> Although easily detectable through the use of behavioral testing and associated with the functional absence of one type of cone, these color vision defects had been thought to be completely benign. However, just as AO imaging provided novel insight into our understanding of normal color vision, it has been instrumental in clarifying the pathogenesis of color vision defects.

Tritan (blue-yellow) defects are caused by missense mutations in the S-opsin gene.<sup>62,63</sup> Recently, Baraas et al.<sup>64</sup> used an AO fundus camera to image the cone mosaic in two related individuals heterozygous for a missense mutation (R283Q) in the S-opsin gene. The father (who was behaviorally a tritanope) demonstrated decreased density, abnormal cone packing, and an absence of S cones, suggesting that at least in this subject, heterozygosity for the R283Q mutation ultimately results in the death of S cones. However, the daughter had a normal appearing mosaic and manifested only very mild tritan errors on a subset of color vision tests. The authors concluded that the phenotypic difference between the father and daughter with the same mutation reflected different stages of disease progression in which dominant negative interactions have compromised the function and viability of S cones. This is based on the supposition that S-opsin mutations that cause autosomal dominant tritan color-vision deficiencies are analogous to rhodopsin mutations that cause autosomal dominant retinitis pigmentosa, where dominant negative interactions between normal and mutant pigment expressed in the same rod lead to the death of the affected rod.<sup>65,66</sup> Previous observations that older tritan subjects tend to have elevated error scores on color vision tests compared to younger tritan subjects support this conclusion.<sup>67</sup> This finding resulted in a new theory on tritan color vision defects, whereby tritan phenotypes caused by S-opsin mutations are associated with the loss of S cones. Future imaging studies directly comparing individuals homozygous for tritan-associated mutations with individuals heterozygous for the same mutations will be needed to confirm this hypothesis.

Red-green defects involve the loss of either L- or M-cone function, resulting in a protan or deutan defect, respectively. The genes encoding the L and M photopigments reside in tandem array on the X-chromosome, thus there is no potential for dominant negative interactions as there is for the tritan defects. In addition, a number of genetic pathways can result in a red-green defect. The first pathway is replication of the L or M genes such that multiple genes of the same type are arranged in the first two positions of the array. Because only the first two

opsin genes are typically expressed, these genotypes result in a color deficient phenotype.<sup>68,69</sup> The second pathway is the reduction to a single gene at the genetic locus. A third cause of red-green color vision deficiency is the presence of an inactivating mutation within one of the genes in the L/M array. These were first thought to involve missense mutations that result in expression of non-functional pigment, the most common mutation being the substitution of arginine for cysteine at position 203 (C203R).<sup>69–71</sup> AO imaging has shown that these pathways differentially affect the integrity of the cone mosaic (Fig. 3), underscoring the fact that red-green defects are not all benign nor do they all share the same cellular phenotype.

In 2004, data were published showing that an individual with an inactivating mutation (“LIAVA”) in one X-linked cone opsin gene had a significantly disrupted cone mosaic, with about 35% of the foveal mosaic occupied by dark gaps (Fig. 3B).<sup>72</sup> These gaps presumably represent the subset of non-functioning cones that contained the inactive opsin. This clarified a fundamental question about what happens to cones in red-green color vision defects. Additional work by the same group showed that a different mutation (the C203R folding mutation) also resulted in disruption of the cone mosaic; however, the spatial arrangement of the remaining cones was different than that in the LIAVA retina (Fig. 3C).<sup>73</sup> The comparison of the C203R retinas to LIAVA retinas revealed a subtle but important difference in the arrangement of the remaining cones. The cones in the C203R retina were more regularly packed than those in the LIAVA retina, suggesting a difference in either the timing of the cone loss, or a difference in the degree of cone loss. Cone mosaic organization and density in the C203R retina suggests that the cones expressing the C203R retina had degenerated completely, whereas those in the LIAVA retina were still present (although not functioning or waveguiding). This is supported by data showing that the cone locations and cone density have not changed in the subject’s LIAVA retina over a period of 6 years.<sup>74</sup>

## Albinism

Albinism is an inherited disorder of melanin biosynthesis and is associated with a disruption in normal retinal development, with foveal hypoplasia (absence of a foveal pit) being the predominant ocular phenotype. It is well accepted that there is a developmental link between foveal cone packing and formation of the foveal pit.<sup>75–79</sup> Given the observed variation in the degree of foveal hypoplasia observed in albinism,<sup>80,81</sup> one might predict that the degree of foveal cone specialization also varies. Initial insight into this issue came from Marmor et al.,<sup>82</sup> who used AO to image the parafoveal cones in four patients with unspecified foveal hypoplasia. They observed “normal” cone specialization (cone packing and outer nuclear layer thickening), however, no quantitative analysis was provided. More recently, McAllister et al.<sup>83</sup> examined six individuals with albinism and found variation in the degree of foveal hypoplasia and corresponding variation in foveal cone specialization (measuring cone packing gradients and foveal outer segment lengthening). These results confirm that there is a continuum of foveal maturity in albinism on the cellular level, which may prove useful for identifying suitable candidates for novel therapies as they become available. Representative images are shown in Fig. 4. Although albinism subjects generally lack retinal pigment, some subjects have a “leaky” mutation that allows some pigment to be formed, producing pigment clumps in the retina, visualized as areas of hypo- and hyper-reflectance (Fig. 4D). All three individuals with albinism had significant nystagmus; however, the brief exposure duration used to image the cone mosaic mitigated the effect of eye movement on resolving individual cones.

## Retinal Degenerations

Inherited retinal degenerations represent a heterogeneous group of diseases which all produce progressive death of photoreceptors.



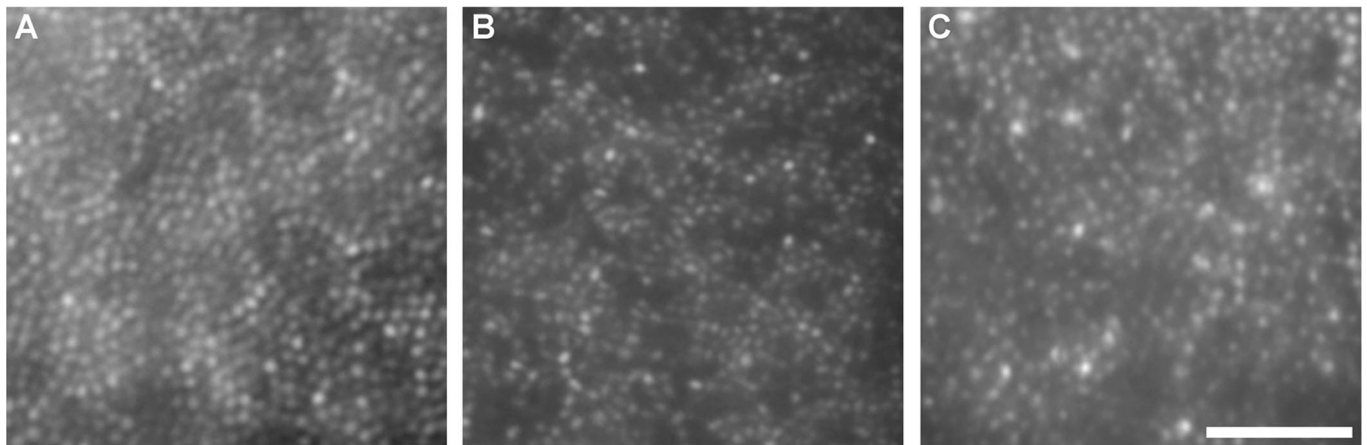

**FIGURE 3.**

Images of the cone mosaic from individuals with different cone opsin mutations. Images are from 1-degree temporal retina from a normal trichromat (A), a dichromat harboring a pigment with the LIAVA polymorphism (B), and a dichromat harboring a pigment with the C203R missense mutation (C). Although both dichromats have approximately the same reduction in cone density (31,771 cones/mm<sup>2</sup> for the LIAVA retina; 27,799 cones/mm<sup>2</sup> for the C203R retina, compared with normal of 55,184 cones/mm<sup>2</sup>), the arrangement of the remaining cone photoreceptors is more regular for the C203R retina.<sup>73</sup> Scale bar is 50  $\mu$ m.



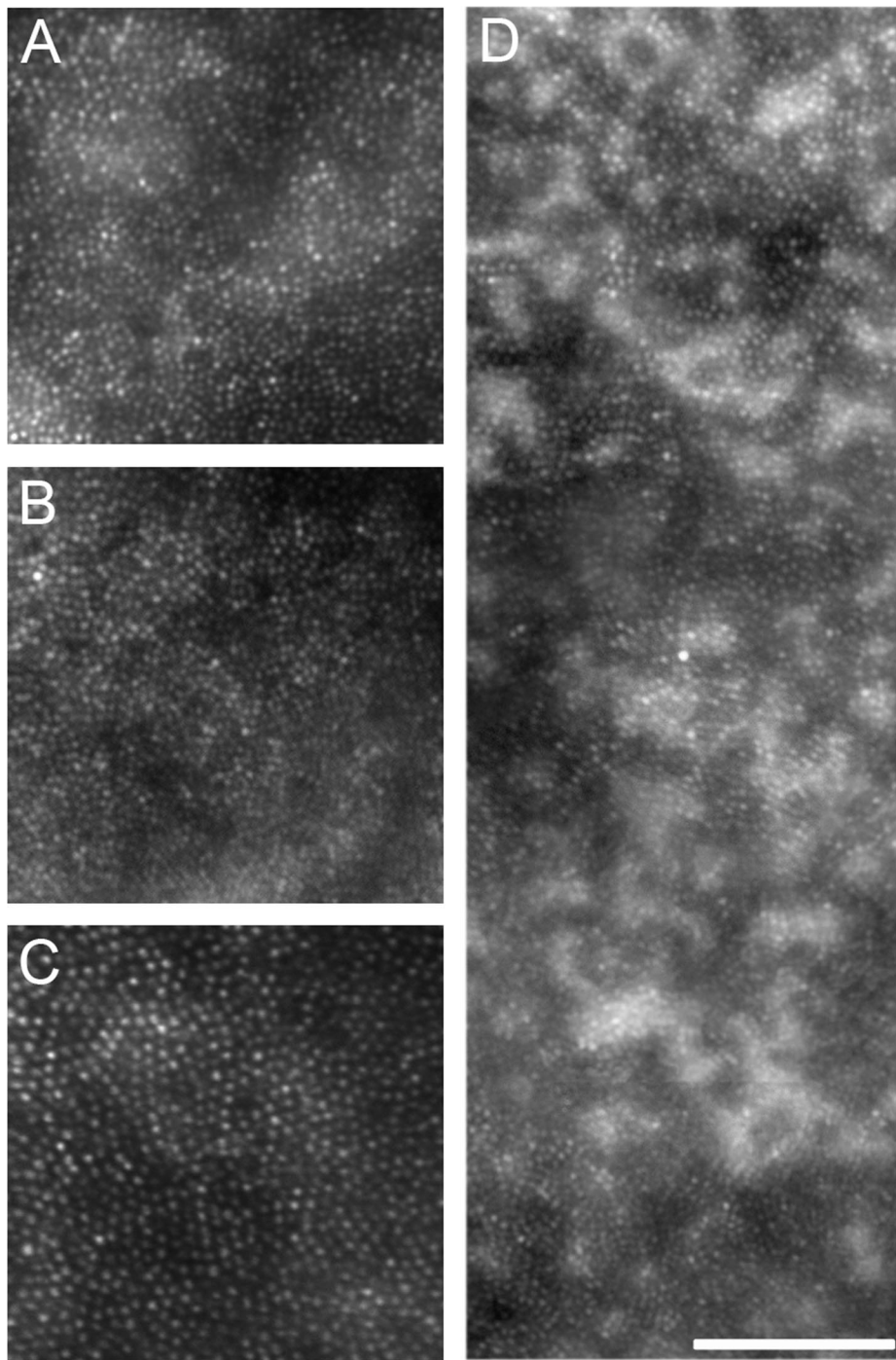

**FIGURE 4.**

Imaging the cone mosaic in albinism. Shown are images of the cone mosaic centered at  $\sim 1$  degree superior retina. The foveal center is located just off the bottom edge of each image. Images from a normal retina (A) and a subject with OCA1B (B) reveal a gradual decrease in cone packing density moving from bottom (inferior retina) to top (superior retina). Image from a subject with OA1 (C) reveals more uniform cone packing density. Cones vary individually in their reflectivity, and there are regional differences in image intensity, but this is in stark contrast to the pigment mottling seen in (D). Scale bar is  $100 \mu\text{m}$ .

Presently, there are no cures, and arguably no effective treatments, to slow or reverse vision loss caused by these diseases. Retinitis pigmentosa, or rod-cone degeneration, affects rods to a greater extent than cones and initially causes loss of peripheral vision and night vision, whereas cone-rod dystrophy (CRD) affects cones to a greater extent than rods and produces loss of visual acuity, central vision, and color vision.

AO was used to first report *in vivo* retinal images of a patient with CRD at a microscopic resolution comparable to that of histology, which revealed a reduction in cone density.<sup>84</sup> Flood-illuminated AO as well as AOSLO imaging of CRD patients revealed dark patches of retina devoid of wave-guiding cones and highly reflective areas of retinal scarring and atrophy in the bull's-eye lesion. The spared retina showed a nearly continuous

photoreceptor mosaic with larger than normal cones, resulting in reduced cone density.<sup>85</sup> Another group demonstrated reduction of cone densities in areas with lower amplitudes of multifocal electroretinogram responses as well as reduced visual sensitivities measured by automated perimetry in a series of retinal dystrophy cases.<sup>86</sup> More recently, it was shown that patients with retinitis pigmentosa and CRD show different patterns of cone loss; primary cone degenerations cause increased cone spacing centrally, whereas rod-cone degeneration causes cone cell death adjacent to scotomas beginning around 10 degree eccentric to fixation, the retinal region with the highest density of rods.<sup>31</sup> Fig. 5 shows images from a patient with autosomal dominant retinitis pigmentosa. The AOSLO images reveal a disrupted cone mosaic and in areas of extensive cone loss, the RPE mosaic can be directly visualized (also see ref. 50). AOSLO imaging has also been used to study cone photoreceptor structure in eyes with specific genetic mutations, such as mutations in rhodopsin<sup>31</sup> and ABCA4, the genetic defect present in most patients with autosomal recessively inherited Stargardt disease,<sup>87</sup> providing high-resolution phenotypic char-

acterization of patients with known genotypes. Moving forward, the combination of AO imaging with molecular genetic information may provide insight into the etiology of various retinal degenerations. In addition, assessment of the relative integrity of the photoreceptor mosaic may be useful for identifying individuals who may be good candidates for experimental therapies such as gene therapy and may permit specific areas of retained photoreceptor structure to be targeted for treatment.<sup>49,88</sup>

### Mitochondrial DNA T8993C Mutation

Cone photoreceptors are highly metabolically active, and their inner segments are packed with mitochondria. It is not clear if the high density of mitochondria present in cone inner segments is necessary simply to meet metabolic requirements, or whether it serves some structural or optical function. A mitochondrial DNA mutation in the *ATPase6* gene in which a cystidine is substituted for a thymidine at position 8993, results in a syndrome known as neurogenic weakness, ataxia, and retinitis pigmentosa. Mitochondrial mutations are distinguished



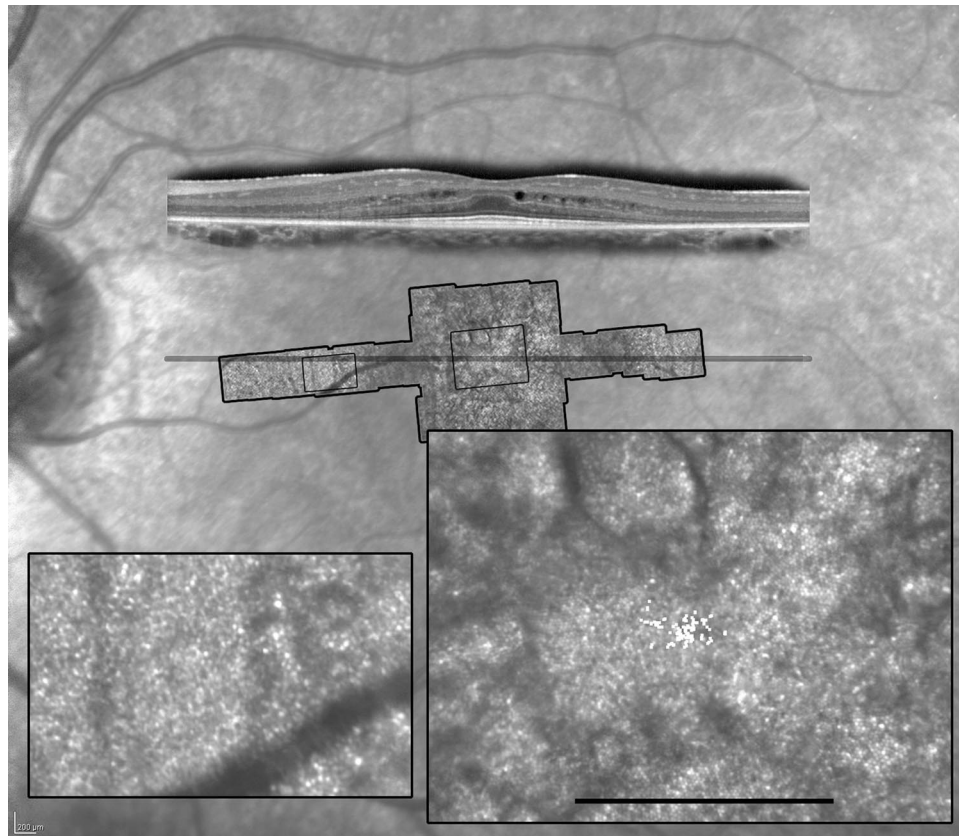

**FIGURE 5.**

Image from a patient with autosomal dominant retinitis pigmentosa. The background is an infra-red SLO image from the Heidelberg Spectralis. The line indicates the location of the SD-OCT scan, which goes through fixation. The SD-OCT scan shows that photoreceptors are preserved in the central macula only with attenuation of outer retinal layers beginning about 6 degrees eccentric to fixation and also reveals the presence of mild cystoid macular edema. A reduced-scale AOSLO montage is aligned and superimposed on the background image. The insets are full scale-sections of the AOSLO montage at two locations indicated by the black squares. The left inset is from the advancing front of degeneration, and RPE cells are clearly seen as a polygonal network of cells comprising the left half of the image. Some irregularly distributed cones are still visible on the right side of the image, albeit at a lower density than normal. The right inset is of the foveal region. Small white squares indicate the locus of fixation. Cones are resolved across most of the field and are lower density than would be found in a normal eye. The dark lines and shadows in the inset do not indicate where cones are lost, but rather are formed by capillaries and the boundaries of the cystic spaces. It is presumed that preserved and functioning cones are likely to be present beneath these shadows, although cones are not clearly seen. Scale bar for the inset is 1 degree.

by a condition known as heteroplasmy in which mitochondria expressing both normal and mutant DNA coexist within the same cell. The percentage of mitochondria expressing the mutation correlates with disease severity, but there is marked variation in the degree of heteroplasmy between different individuals in a family carrying the same mutation, between different tissues within a given individual, and even within individual cells of a single tissue. In a recent article, AOSLO was used to characterize the cone mosaic in a family carrying the T8993C mutation and demonstrated variable disease expression on a cellular level.<sup>89</sup> Patients with the same high level of expression of the mitochondrial mutation showed dramatically different phenotypes ranging from very mild to severe photoreceptor degeneration. Furthermore, there was significant variability in cone spacing and cone packing within individual eyes. The abnormal cone spacing observed in this family was likely a

consequence of cone photoreceptor death caused by the mitochondrial mutation with insufficient synthesis of ATP to meet metabolic needs. However, abnormalities observed in the remaining cones may indicate that cone inner segment mitochondria play an additional role that is essential for normal cone waveguiding.<sup>89</sup> The AOSLO images in this article present the first non-invasive characterization of the effects of mitochondrial mutations on cone photoreceptor structure in living eyes and may provide insight into the role mitochondria play in cone structure and survival.

### Future Directions

What does the future hold for retinal imaging with AO in the clinic? Although established as a powerful research tool for



**FIGURE 6.**

Two prototype clinical AO systems. A and B, Picture of the Imagine Eyes system and corresponding image of the cone mosaic obtained with this system. C and D, Picture of the Physical Sciences Incorporated system and corresponding image of the cone mosaic obtained with this system. Both systems provide qualitatively similar cone contrast and resolution to that obtained by research systems.



nearly two dozen research groups worldwide, AO has yet to achieve widespread clinical use. This is not likely due to a lack of clinical utility, rather a lack of clinical access and availability in addition to the time required to obtain, process, and analyze the images. Important progress has been made in this regard, with a few groups now deploying imaging systems within clinical settings.<sup>3,90,91</sup> One of the other drawbacks of AO systems to date has been their size; however, numerous compact designs have been developed,<sup>3,90–94</sup> and bona fide commercial clinical prototypes are coming on-line. One such device, based on a flood-illuminated design was developed by Imagine Eyes (Orsay, France) and is currently being tested in two hospitals in France. A second device, developed by Physical Sciences Incorporated (Andover, MA), is in phase II clinical testing and integrates AO with a line-scanning laser ophthalmoscope. Both devices feature important advances in control software, enabling use by a wider demographic and, as shown in Fig. 6, they both have small “clinic-friendly” footprints. Work remains to better understand the tradeoffs between different imaging modalities, with recent work showing subtle, but potentially important differences between AO flood-illuminated and AOSLO retinal images.<sup>95</sup>

Beyond simply providing clinicians with higher-resolution views of retinal pathology, there are other exciting applications of AO imaging on the immediate horizon. One of these applications is tracking of disease progression. It has been shown that it is possible to image with cellular resolution in exactly the same retinal area over days,<sup>31</sup> months,<sup>96</sup> and even years.<sup>74,97</sup> The ability to longitudinally track disease progression serves as the foundation for an imaging-based approach to track treatment response with greater sensitivity and on a much shorter time scale than current outcome measures such as visual acuity and visual field sensitivity can allow. Because the rate of disease progression is typically slow in inherited retinal degenerations, it is estimated that patients must be monitored for 7 to 10 years before standard clinical measures of visual function, such as visual acuity and visual field sensitivity, show significant evidence of disease progression in patients with retinitis pigmentosa or Usher syndrome.<sup>98,99</sup> As novel treatments to slow disease progression in inherited retinal degenerations are developed, it will be critical to evaluate the effect treatments have on individual photoreceptor cells. If AO imaging can provide high-resolution, non-invasive measures of cone structure in living patients with retinal degeneration in response to treatments, cone structure may provide a suitable outcome measure to assess experimental treatments in clinical trials. In fact, a recent study found that in three retinal degeneration patients treated with sustained-release CNTF in one eye and a sham surgery in the fellow eye, the rate of cone loss was lower in the CNTF-treated eye than the control eye.<sup>97</sup> Expanding the scope of this study and others will require AO imaging expertise and ability in multiple centers to enable randomized clinical trials to study the effect of treatments on cone structure. AO imaging systems that can be deployed into retina clinics and that can acquire images that can be sent to a centralized reading center for evaluation will be required to incorporate AO images of the

photoreceptor mosaic as valid outcome measures for clinical trials in the future.

## ACKNOWLEDGMENTS

*We thank J. Rha and M. Wagner-Schuman for helpful comments in the preparation of this manuscript. We also thank N. Chateau (Imagine Eyes) and D. X. Hammer (Physical Sciences Incorporated) for providing images from their clinical AO systems.*

*JC is the recipient of a Career Development Award from Research to Prevent Blindness. JLD is the recipient of a Career Development Award and Physician Scientist Award from Research to Prevent Blindness and a Career Development Award and Clinician Center Grant from the Foundation Fighting Blindness. The writing of this manuscript was supported in part by National Eye Institute, National Institute of Health grants T32EY014537 (AMD), R01EY017607 (JC), EY002162 (JLD), & R01EY014375 BRP (AR), grants from That Man May See, Inc. (JLD), The Bernard Newcomb Macular Degeneration Fund (JLD), Hope for Vision (JC & JLD), and unrestricted departmental grants from Research to Prevent Blindness (Medical College of Wisconsin, UCSF Department of Ophthalmology).*

*AR holds U.S. Patent 7,118,216, “Method and Apparatus for Using Adaptive Optics in a Scanning Laser Ophthalmoscope.”*

*None of the other authors has any commercial interests in any of the products or devices mentioned in the article.*

*Received May 13, 2010; accepted August 27, 2010.*

## REFERENCES

1. Tyson RK. Principles of Adaptive Optics. Boston: Academic Press, Inc.; 1991.
2. Porter J, Queener H, Lin J, Thorn K, Awwal A, eds. Adaptive Optics for Vision Science: Principles, Practices, Design, and Applications. Hoboken, NJ: Wiley Interscience; 2006.
3. Chen DC, Jones SM, Silva DA, Olivier SS. High-resolution adaptive optics scanning laser ophthalmoscope with dual deformable mirrors. *J Opt Soc Am (A)* 2007;24:1305–12.
4. Zawadzki RJ, Choi SS, Werner JS, Jones SM, Chen D, Olivier SS, Zhang Y, Rha J, Cense B, Miller DT. Two Deformable Mirror Adaptive Optics System for in vivo Retinal Imaging with Optical Coherence Tomography. In Biomedical Optics. Technical Digest (CD) (Optical Society of America, 2006), paper WC2.
5. Zou W, Qi X, Burns SA. Wavefront-aberration sorting and correction for a dual-deformable-mirror adaptive-optics system. *Opt Lett* 2008;33:2602–4.
6. Li C, Sredar N, Ivers KM, Queener H, Porter J. A correction algorithm to simultaneously control dual deformable mirrors in a woofer-tweeter adaptive optics system. *Opt Express* 2010;18:16671–84.
7. Hofer H, Chen L, Yoon GY, Singer B, Yamauchi Y, Williams DR. Improvement in retinal image quality with dynamic correction of the eye's aberrations. *Opt Express* 2001;8:631–43.
8. Zou W, Burns SA. High-accuracy wavefront control for retinal imaging with Adaptive-Influence-Matrix Adaptive Optics. *Opt Express* 2009;17:20167–77.
9. Hofer H, Chen L, Yoon GY, Singer B, Yamauchi Y, Williams DR. Improvement in retinal image quality with dynamic correction of the eye's aberrations. *Opt Express* 2001;8:631–43.
10. Liang J, Williams DR, Miller DT. Supernormal vision and high-resolution retinal imaging through adaptive optics. *J Opt Soc Am (A)* 1997;14:2884–92.
11. Roorda A, Williams DR. Optical fiber properties of individual human cones. *J Vis* 2002;2:404–12.
12. Pallikaris A, Williams DR, Hofer H. The reflectance of single cones in the living human eye. *Invest Ophthalmol Vis Sci* 2003;44:4580–92.

13. Putnam NM, Hofer HJ, Doble N, Chen L, Carroll J, Williams DR. The locus of fixation and the foveal cone mosaic. *J Vis* 2005;5:632–9.
14. Rha J, Jonnal RS, Thorn KE, Qu J, Zhang Y, Miller DT. Adaptive optics flood-illumination camera for high speed retinal imaging. *Opt Express* 2006;14:4552–69.
15. Roorda A, Romero-Borja F, Donnelly W III, Queener H, Hebert T, Campbell M. Adaptive optics scanning laser ophthalmoscopy. *Opt Express* 2002;10:405–12.
16. Romero-Borja F, Venkateswaran K, Roorda A, Hebert T. Optical slicing of human retinal tissue in vivo with the adaptive optics scanning laser ophthalmoscope. *Appl Opt* 2005;44:4032–40.
17. Roorda A. Applications of adaptive optics scanning laser ophthalmoscopy. *Optom Vis Sci* 2010;87:260–8.
18. Zhang Y, Roorda A. Evaluating the lateral resolution of the adaptive optics scanning laser ophthalmoscope. *J Biomed Opt* 2006;11:014002.
19. Huang D, Swanson EA, Lin CP, Schuman JS, Stinson WG, Chang W, Hee MR, Flotte T, Gregory K, Puliafito CA, Fujimoto JG. Optical coherence tomography. *Science* 1991;254:1178–81.
20. Drexler W, Chen Y, Aguirre A, Považay B, Unterhuber A, Fujimoto JG. Ultrahigh resolution optical coherence tomography. In: Drexler W, Fujimoto JG, eds. *Optical Coherence Tomography: Technology and Applications*. Berlin: Springer; 2008:239–80.
21. Fernández EJ, Unterhuber A, Považay B, Hermann B, Artal P, Drexler W. Chromatic aberration correction of the human eye for retinal imaging in the near infrared. *Opt Express* 2006;14:6213–25.
22. Zawadzki RJ, Cense B, Zhang Y, Choi SS, Miller DT, Werner JS. Ultrahigh-resolution optical coherence tomography with monochromatic and chromatic aberration correction. *Opt Express* 2008;16:8126–43.
23. Hermann B, Fernandez EJ, Unterhuber A, Sattmann H, Fercher AF, Drexler W, Prieto PM, Artal P. Adaptive-optics ultrahigh-resolution optical coherence tomography. *Opt Lett* 2004;29:2142–4.
24. Zhang Y, Rha J, Jonnal R, Miller D. Adaptive optics parallel spectral domain optical coherence tomography for imaging the living retina. *Opt Express* 2005;13:4792–811.
25. Zhang Y, Cense B, Rha J, Jonnal RS, Gao W, Zawadzki RJ, Werner JS, Jones S, Olivier S, Miller DT. High-speed volumetric imaging of cone photoreceptors with adaptive optics spectral-domain optical coherence tomography. *Opt Express* 2006;14:4380–94.
26. Fernández EJ, Hermann B, Považay B, Unterhuber A, Sattmann H, Hofer B, Ahnelt PK, Drexler W. Ultrahigh resolution optical coherence tomography and pancorrection for cellular imaging of the living human retina. *Opt Express* 2008;16:11083–94.
27. Zawadzki RJ, Choi SS, Fuller AR, Evans JW, Hamann B, Werner JS. Cellular resolution volumetric in vivo retinal imaging with adaptive optics-optical coherence tomography. *Opt Express* 2009;17:4084–94.
28. Torti C, Považay B, Hofer B, Unterhuber A, Carroll J, Ahnelt PK, Drexler W. Adaptive optics optical coherence tomography at 120,000 depth scans/s for non-invasive cellular phenotyping of the living human retina. *Opt Express* 2009;17:19382–400.
29. Pircher M, Baumann B, Gotzinger E, Hitzinger CK. Retinal cone mosaic imaged with transverse scanning optical coherence tomography. *Opt Lett* 2006;31:1821–3.
30. Potsaid B, Gorczynska I, Srinivasan VJ, Chen Y, Jiang J, Cable A, Fujimoto JG. Ultrahigh speed spectral/Fourier domain OCT ophthalmic imaging at 70,000 to 312,500 axial scans per second. *Opt Express* 2008;16:15149–69.
31. Duncan JL, Zhang Y, Gandhi J, Nakanishi C, Othman M, Branham KE, Swaroop A, Roorda A. High-resolution imaging with adaptive optics in patients with inherited retinal degeneration. *Invest Ophthalmol Vis Sci* 2007;48:3283–91.
32. Chui TY, Song H, Burns SA. Adaptive-optics imaging of human cone photoreceptor distribution. *J Opt Soc Am (A)* 2008;25:3021–9.
33. Roorda A, Williams DR. The arrangement of the three cone classes in the living human eye. *Nature* 1999;397:520–2.
34. Brainard DH, Roorda A, Yamauchi Y, Calderone JB, Metha A, Neitz M, Neitz J, Williams DR, Jacobs GH. Functional consequences of the relative numbers of L and M cones. *J Opt Soc Am (A)* 2000;17:607–14.
35. Yamauchi Y, Williams DR, Brainard DH, Roorda A, Carroll J, Neitz M, Neitz J, Calderone JB, Jacobs GH. What determines unique yellow, L/M cone ratio or visual experience? In: *Proceedings of the 9th Congress of the International Color Association*, Rochester, NY, June 24, 2001. SPIE Vol. 4421. Bellingham, WA: SPIE; 2002:275–8.
36. Hofer H, Singer B, Williams DR. Different sensations from cones with the same photopigment. *J Vis* 2005;5:444–54.
37. Jonnal RS, Rha J, Zhang Y, Cense B, Gao W, Miller DT. In vivo functional imaging of human cone photoreceptors. *Opt Express* 2007;15:16141–60.
38. Rha J, Schroeder B, Godara P, Carroll J. Variable optical activation of human cone photoreceptors visualized using a short coherence light source. *Opt Lett* 2009;34:3782–4.
39. Jonnal RS, Besecker JR, Derby JC, Kocaoglu OP, Cense B, Gao W, Wang Q, Miller DT. Imaging outer segment renewal in living human cone photoreceptors. *Opt Express* 2010;18:5257–70.
40. Pallikaris A. Adaptive optics ophthalmoscopy: results and applications. *J Refract Surg* 2005;21:S570–4.
41. Abramoff MD, Kwon YH, Ts'o D, Soliz P, Zimmerman B, Pokorny J, Kardon R. Visual stimulus-induced changes in human near-infrared fundus reflectance. *Invest Ophthalmol Vis Sci* 2006;47:715–21.
42. Grieve K, Roorda A. Intrinsic signals from human cone photoreceptors. *Invest Ophthalmol Vis Sci* 2008;49:713–9.
43. Schallek J, Li H, Kardon R, Kwon Y, Abramoff M, Soliz P, Ts'o D. Stimulus-evoked intrinsic optical signals in the retina: spatial and temporal characteristics. *Invest Ophthalmol Vis Sci* 2009;50:4865–72.
44. Alpern M, Ching CC, Kitahara K. The directional sensitivity of retinal rods. *J Physiol* 1983;343:577–92.
45. van Loo JA Jr, Enoch JM. The scotopic Stiles-Crawford effect. *Vision Res* 1975;15:1005–9.
46. Nordby K, Sharpe LT. The directional sensitivity of the photoreceptors in the human achromat. *J Physiol* 1988;399:267–81.
47. Polyak SL. *The Retina: The Anatomy and the Histology of the Retina in Man, Ape, and Monkey, Including the Consideration of Visual Functions, the History of Physiological Optics, and the Histological Laboratory Technique*. Chicago, IL: The University of Chicago Press; 1941.
48. Choi SS, Doble N, Christou J, Plandowski J, Enoch J, Williams D. In vivo imaging of the human rod photoreceptor mosaic. *Invest Ophthalmol Vis Sci* 2004;45:E-abstract 2794.
49. Carroll J, Choi SS, Williams DR. In vivo imaging of the photoreceptor mosaic of a rod monochromat. *Vision Res* 2008;48:2564–8.
50. Roorda A, Zhang Y, Duncan JL. High-resolution in vivo imaging of the RPE mosaic in eyes with retinal disease. *Invest Ophthalmol Vis Sci* 2007;48:2297–303.
51. Morgan JI, Dubra A, Wolfe R, Merigan WH, Williams DR. In vivo autofluorescence imaging of the human and macaque retinal pigment epithelial cell mosaic. *Invest Ophthalmol Vis Sci* 2009;50:1350–9.

52. Martin JA, Roorda A. Direct and noninvasive assessment of parafoveal capillary leukocyte velocity. *Ophthalmology* 2005;112:2219–24.
53. Martin JA, Roorda A. Pulsatility of parafoveal capillary leukocytes. *Exp Eye Res* 2009;88:356–60.
54. Tam J, Martin JA, Roorda A. Noninvasive visualization and analysis of parafoveal capillaries in humans. *Invest Ophthalmol Vis Sci* 2010;51:1691–8.
55. Zeffren BS, Applegate RA, Bradley A, van Heuven WA. Retinal fixation point location in the foveal avascular zone. *Invest Ophthalmol Vis Sci* 1990;31:2099–105.
56. Provis JM, Hendrickson AE. The foveal avascular region of developing human retina. *Arch Ophthalmol* 2008;126:507–11.
57. Sharpe LT, Stockman A, Jagle H, Knau H, Klausen G, Reitner A, Nathans J. Red, green, and red-green hybrid pigments in the human retina: correlations between deduced protein sequences and psychophysically measured spectral sensitivities. *J Neurosci* 1998;18:10053–69.
58. Neitz M, Balding SD, McMahon C, Sjoberg SA, Neitz J. Topography of long- and middle-wavelength sensitive cone opsin gene expression in human and Old World monkey retina. *Vis Neurosci* 2006;23:379–85.
59. Neitz M, Neitz J, Jacobs GH. Spectral tuning of pigments underlying red-green color vision. *Science* 1991;252:971–4.
60. Nathans J, Piantanida TP, Eddy RL, Shows TB, Hogness DS. Molecular genetics of inherited variation in human color vision. *Science* 1986;232:203–10.
61. Nathans J, Maumenee IA, Zrenner E, Sadowski B, Sharpe LT, Lewis RA, Hansen E, Rosenberg P, Schwartz M, Heckenlively JR, Traboulsi E, Klingaman R, Bech-hansen NT, LaRouche GR, Pagon RA, Murphy WH, Weleber RG. Genetic heterogeneity among blue-cone monochromats. *Am J Hum Genet* 1993;53:987–1000.
62. Weitz CJ, Miyake Y, Shinzato K, Montag E, Zrenner E, Went LN, Nathans J. Human tritanopia associated with two amino acid substitutions in the blue-sensitive opsin. *Am J Hum Genet* 1992;50:498–507.
63. Weitz CJ, Went LN, Nathans J. Human tritanopia associated with a third amino acid substitution in the blue-sensitive visual pigment. *Am J Hum Genet* 1992;51:444–6.
64. Baraas RC, Carroll J, Gunther KL, Chung M, Williams DR, Foster DH, Neitz M. Adaptive optics retinal imaging reveals S-cone dystrophy in tritan color-vision deficiency. *J Opt Soc Am (A)* 2007;24:1438–47.
65. Dryja TP, Hahn LB, Cowley GS, McGee TL, Berson EL. Mutation spectrum of the rhodopsin gene among patients with autosomal dominant retinitis pigmentosa. *Proc Natl Acad Sci U S A* 1991;88:9370–4.
66. Sung CH, Schneider BG, Agarwal N, Papermaster DS, Nathans J. Functional heterogeneity of mutant rhodopsins responsible for autosomal dominant retinitis pigmentosa. *Proc Natl Acad Sci U S A* 1991;88:8840–4.
67. Went LN, Pronk N. The genetics of tritan disturbances. *Hum Genet* 1985;69:255–62.
68. Deeb SS, Lindsey DT, Hibiya Y, Sanocki E, Winderickx J, Teller DY, Motulsky AG. Genotype-phenotype relationships in human red/green color-vision defects: molecular and psychophysical studies. *Am J Hum Genet* 1992;51:687–700.
69. Neitz M, Carroll J, Renner A, Knau H, Werner JS, Neitz J. Variety of genotypes in males diagnosed as dichromatic on a conventional clinical anomaloscope. *Vis Neurosci* 2004;21:205–16.
70. Bollinger K, Bialozynski C, Neitz J, Neitz M. The importance of deleterious mutations of M pigment genes as a cause of color vision defects. *Color Res Appl* 2001;26:S100–5.
71. Winderickx J, Sanocki E, Lindsey DT, Teller DY, Motulsky AG, Deeb SS. Defective colour vision associated with a missense mutation in the human green visual pigment gene. *Nat Genet* 1992;1:251–6.
72. Carroll J, Neitz M, Hofer H, Neitz J, Williams DR. Functional photoreceptor loss revealed with adaptive optics: an alternate cause of color blindness. *Proc Natl Acad Sci U S A* 2004;101:8461–6.
73. Carroll J, Baraas RC, Wagner-Schuman M, Rha J, Siebe CA, Sloan C, Tait DM, Thompson S, Morgan JI, Neitz J, Williams DR, Foster DH, Neitz M. Cone photoreceptor mosaic disruption associated with Cys203Arg mutation in the M-cone opsin. *Proc Natl Acad Sci U S A* 2009;106:20948–53.
74. Rha J, Dubis AM, Wagner-Schuman M, Tait DM, Godara P, Schroeder B, Stepien K, Carroll J. Spectral domain optical coherence tomography and adaptive optics: imaging photoreceptor layer morphology to interpret preclinical phenotypes. *Adv Exp Med Biol* 2010;664:309–16.
75. Yuodelis C, Hendrickson A. A qualitative and quantitative analysis of the human fovea during development. *Vision Res* 1986;26:847–55.
76. Diaz-Araya C, Provis JM. Evidence of photoreceptor migration during early foveal development: a quantitative analysis of human fetal retinae. *Vis Neurosci* 1992;8:505–14.
77. Springer AD, Hendrickson AE. Development of the primate area of high acuity, 3: temporal relationships between pit formation, retinal elongation and cone packing. *Vis Neurosci* 2005;22:171–85.
78. Hendrickson A, Troilo D, Possin D, Springer A. Development of the neural retina and its vasculature in the marmoset *Callithrix jacchus*. *J Comp Neurol* 2006;497:270–86.
79. Hammer DX, Iftimia NV, Ferguson RD, Bigelow CE, Ustun TE, Barnaby AM, Fulton AB. Foveal fine structure in retinopathy of prematurity: an adaptive optics Fourier domain optical coherence tomography study. *Invest Ophthalmol Vis Sci* 2008;49:2061–70.
80. Harvey PS, King RA, Summers CG. Spectrum of foveal development in albinism detected with optical coherence tomography. *J AAPOS* 2006;10:237–42.
81. Seo JH, Yu YS, Kim JH, Choung HK, Heo JW, Kim SJ. Correlation of visual acuity with foveal hypoplasia grading by optical coherence tomography in albinism. *Ophthalmology* 2007;114:1547–51.
82. Marmor MF, Choi SS, Zawadzki RJ, Werner JS. Visual insignificance of the foveal pit: reassessment of foveal hypoplasia as fovea plana. *Arch Ophthalmol* 2008;126:907–13.
83. McAllister JT, Dubis AM, Tait DM, Ostler S, Rha J, Stepien KE, Summers CG, Carroll J. Arrested development: high-resolution imaging of foveal morphology in albinism. *Vision Res* 2010;50:810–7.
84. Roorda A. Adaptive optics ophthalmoscopy. *J Refract Surg* 2000;16:S602–7.
85. Wolfing JI, Chung M, Carroll J, Roorda A, Williams DR. High-resolution retinal imaging of cone-rod dystrophy. *Ophthalmology* 2006;113:1019.e1.
86. Choi SS, Doble N, Hardy JL, Jones SM, Keltner JL, Olivier SS, Werner JS. In vivo imaging of the photoreceptor mosaic in retinal dystrophies and correlations with visual function. *Invest Ophthalmol Vis Sci* 2006;47:2080–92.
87. Chen Y, Roorda A, Duncan JL. Advances in imaging of Stargardt disease. *Adv Exp Med Biol* 2010;664:333–40.
88. Jacobson SG, Aleman TS, Cideciyan AV, Sumaroka A, Schwartz SB, Windsor EA, Traboulsi EI, Heon E, Pittler SJ, Milam AH, Maguire AM, Palczewski K, Stone EM, Bennett J. Identifying photoreceptors in blind eyes caused by RPE65 mutations: prerequisite for human gene therapy success. *Proc Natl Acad Sci U S A* 2005;102:6177–82.
89. Yoon MK, Roorda A, Zhang Y, Nakanishi C, Wong LJ, Zhang Q,

- Gillum L, Green A, Duncan JL. Adaptive optics scanning laser ophthalmoscopy images in a family with the mitochondrial DNA T8993C mutation. *Invest Ophthalmol Vis Sci* 2009;50:1838–47.
90. Zhang Y, Poonja S, Roorda A. MEMS-based adaptive optics scanning laser ophthalmoscopy. *Opt Lett* 2006;31:1268–70.
  91. Mujat M, Ferguson RD, Patel AH, Ifimia N, Lue N, Hammer DX. High resolution multimodal clinical ophthalmic imaging system. *Opt Express* 2010;18:11607–21.
  92. Bigelow CE, Ifimia NV, Ferguson RD, Ustun TE, Bloom B, Hammer DX. Compact multimodal adaptive-optics spectral-domain optical coherence tomography instrument for retinal imaging. *J Opt Soc Am (A)* 2007;24:1327–36.
  93. Burns SA, Tumber R, Elsner AE, Ferguson D, Hammer DX. Large-field-of-view, modular, stabilized, adaptive-optics-based scanning laser ophthalmoscope. *J Opt Soc Am (A)* 2007;24:1313–26.
  94. Mujat M, Ferguson RD, Ifimia N, Hammer DX. Compact adaptive optics line scanning ophthalmoscope. *Opt Express* 2009;17:10242–58.
  95. Carroll J, Rossi EA, Porter J, Neitz J, Roorda A, Williams DR, Neitz M. Deletion of the X-linked opsin gene array locus control region (LCR) results in disruption of the cone mosaic. *Vision Res* 2010;50:1989–99.
  96. Bhatt SS, Rha J, Carroll J, Stepien K. Imaging photoreceptor structure in punctate inner choroidopathy using adaptive optics ophthalmoscopy and spectral domain optical coherence tomography. *Invest Ophthalmol Vis Sci* 2010;51:E-abstract 2332.
  97. Talcott KE, Sundquist S, Solovyev A, Lujan BJ, Tao W, Roorda A, Duncan JL. High-resolution in-vivo imaging of cone photoreceptors in eyes treated with sustained-release ciliary neurotrophic factor in patients with retinitis pigmentosa. *Invest Ophthalmol Vis Sci* 2010;51:E-abstract 1385.
  98. Grover S, Fishman GA, Anderson RJ, Alexander KR, Derlacki DJ. Rate of visual field loss in retinitis pigmentosa. *Ophthalmology* 1997;104:460–5.
  99. Fishman GA, Bozbeyoglu S, Massof RW, Kimberling W. Natural course of visual field loss in patients with Type 2 Usher syndrome. *Retina* 2007;27:601–8.
  100. Carroll J, Gray DC, Roorda A, Williams DR. Recent advances in retinal imaging with adaptive optics. *Opt Photon News* 2005;16:36–42.

**Joseph Carroll**

*Medical College of Wisconsin*

*The Eye Institute*

*925 N. 87th Street*

*Milwaukee, Wisconsin 53226*

*e-mail: jcarroll@mcw.edu*