



ward's
science+

Cat Visual Dissection Guide

Illustrated by Raymond Szigeti and Leah Hofgesang



Orientation



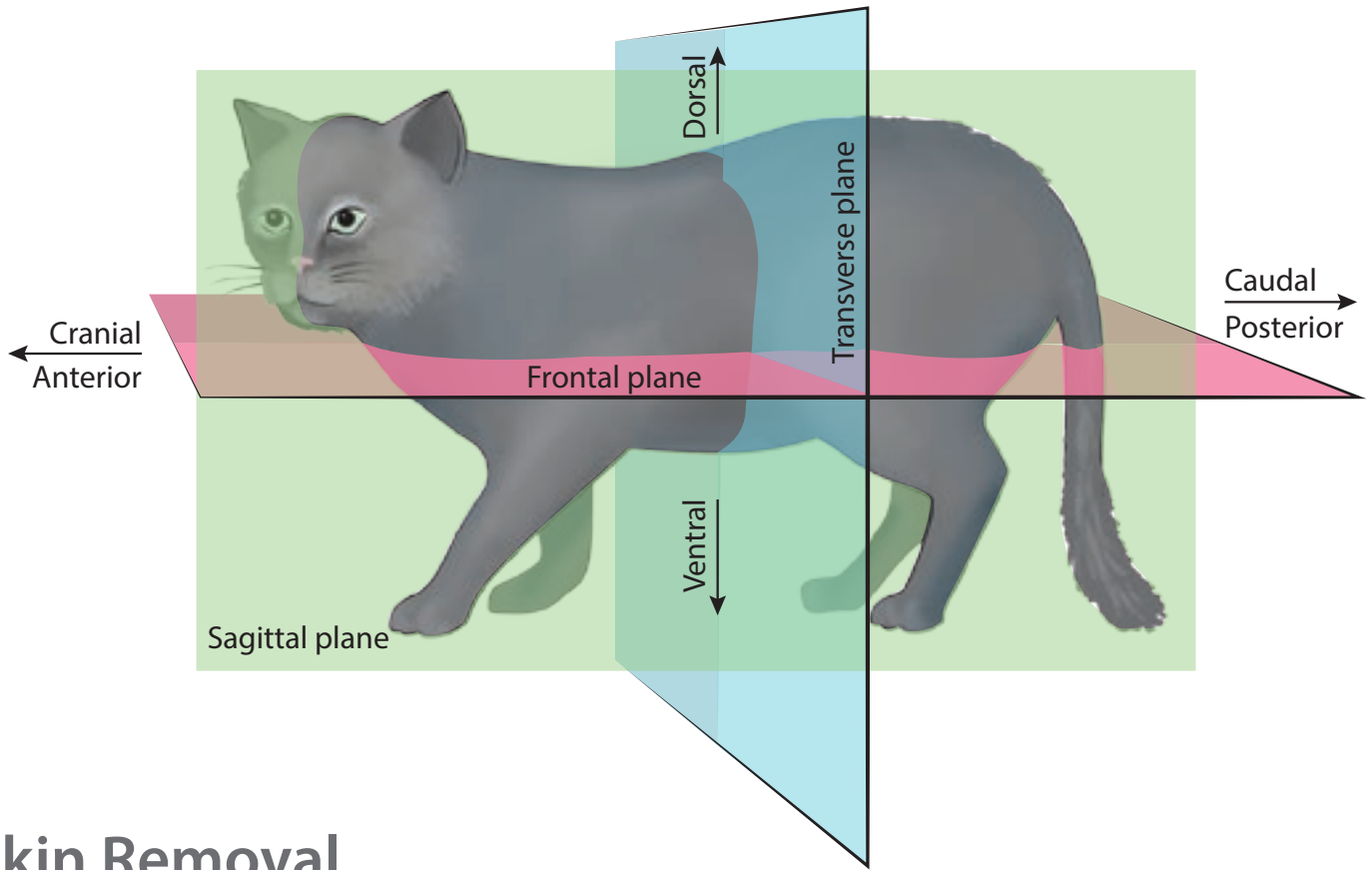

Skin Removal Incisions



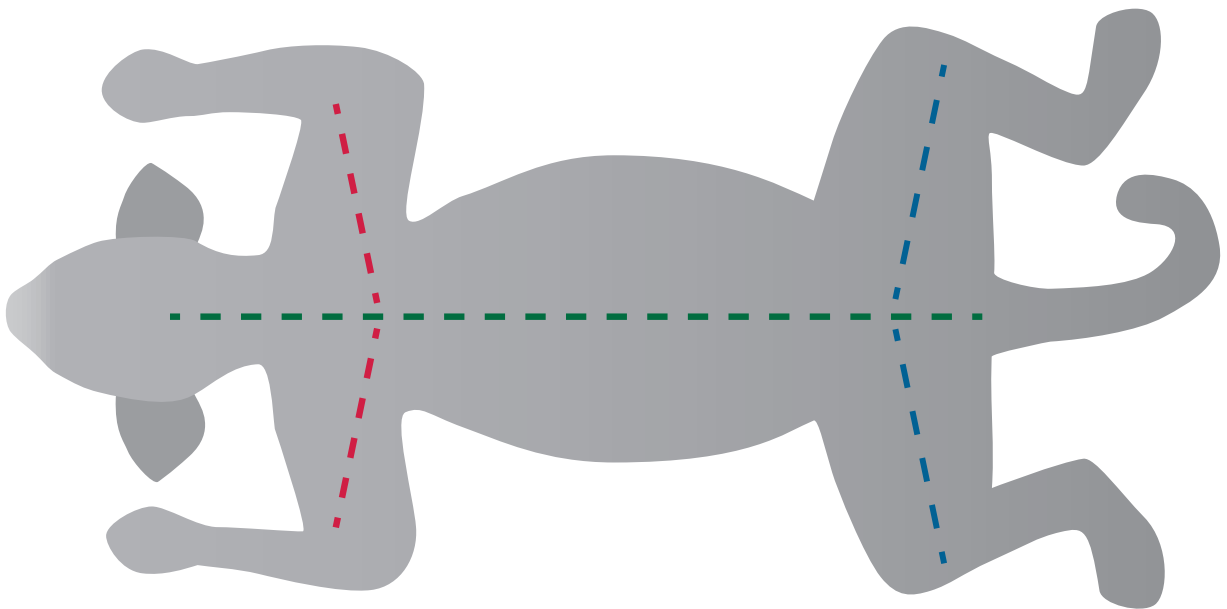

Dorsal Muscles



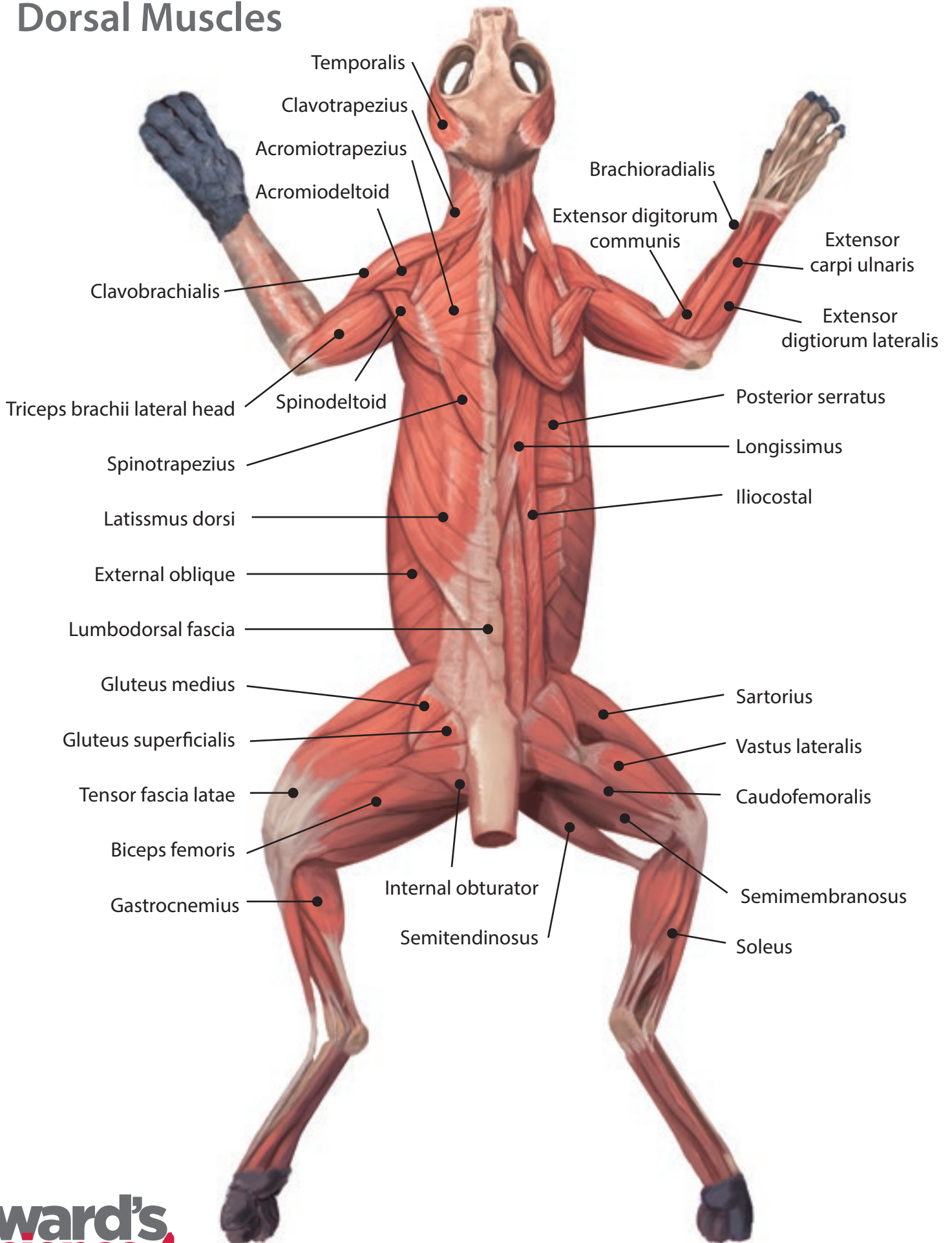

Ventral Muscles



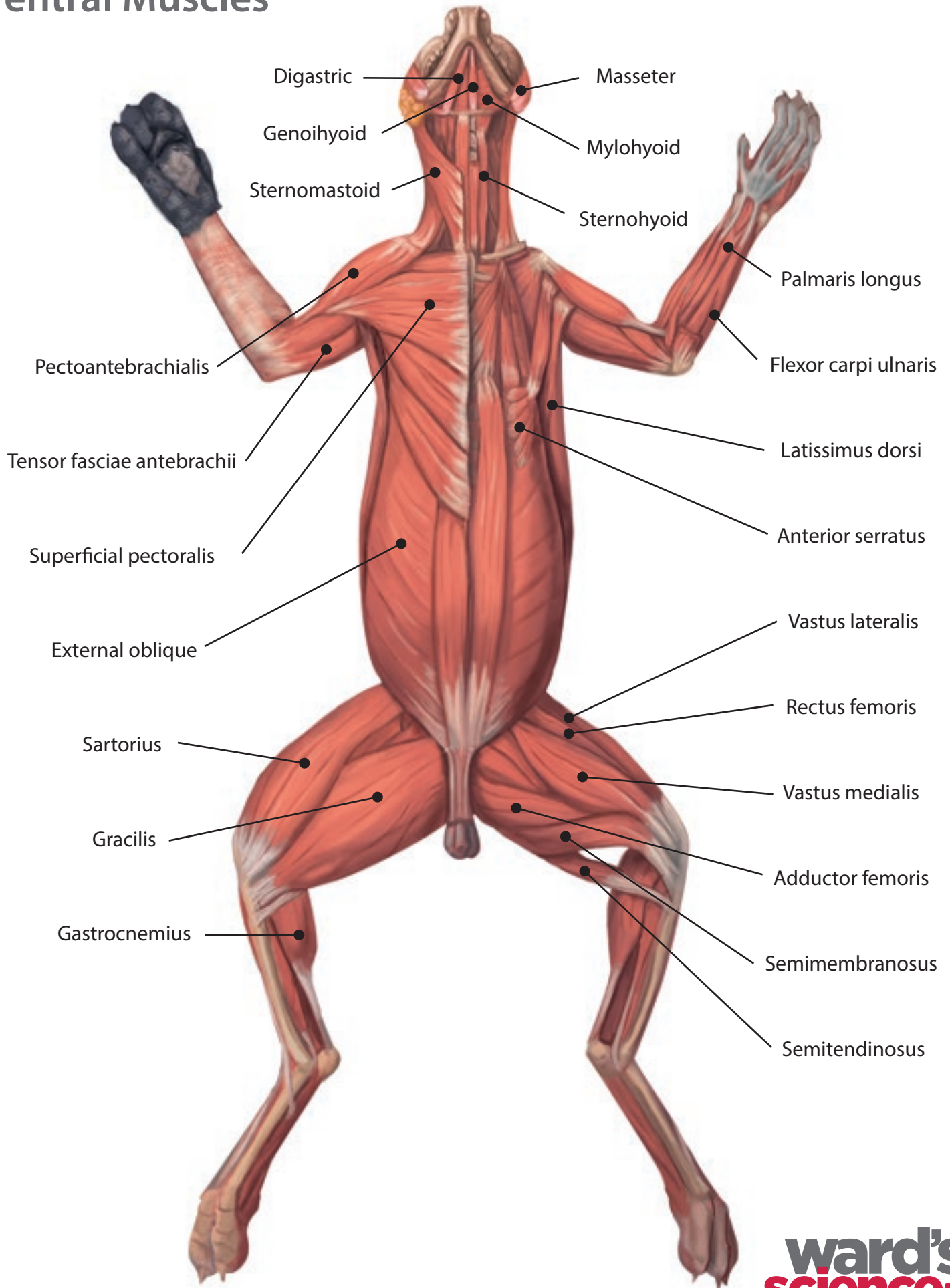

Incisions



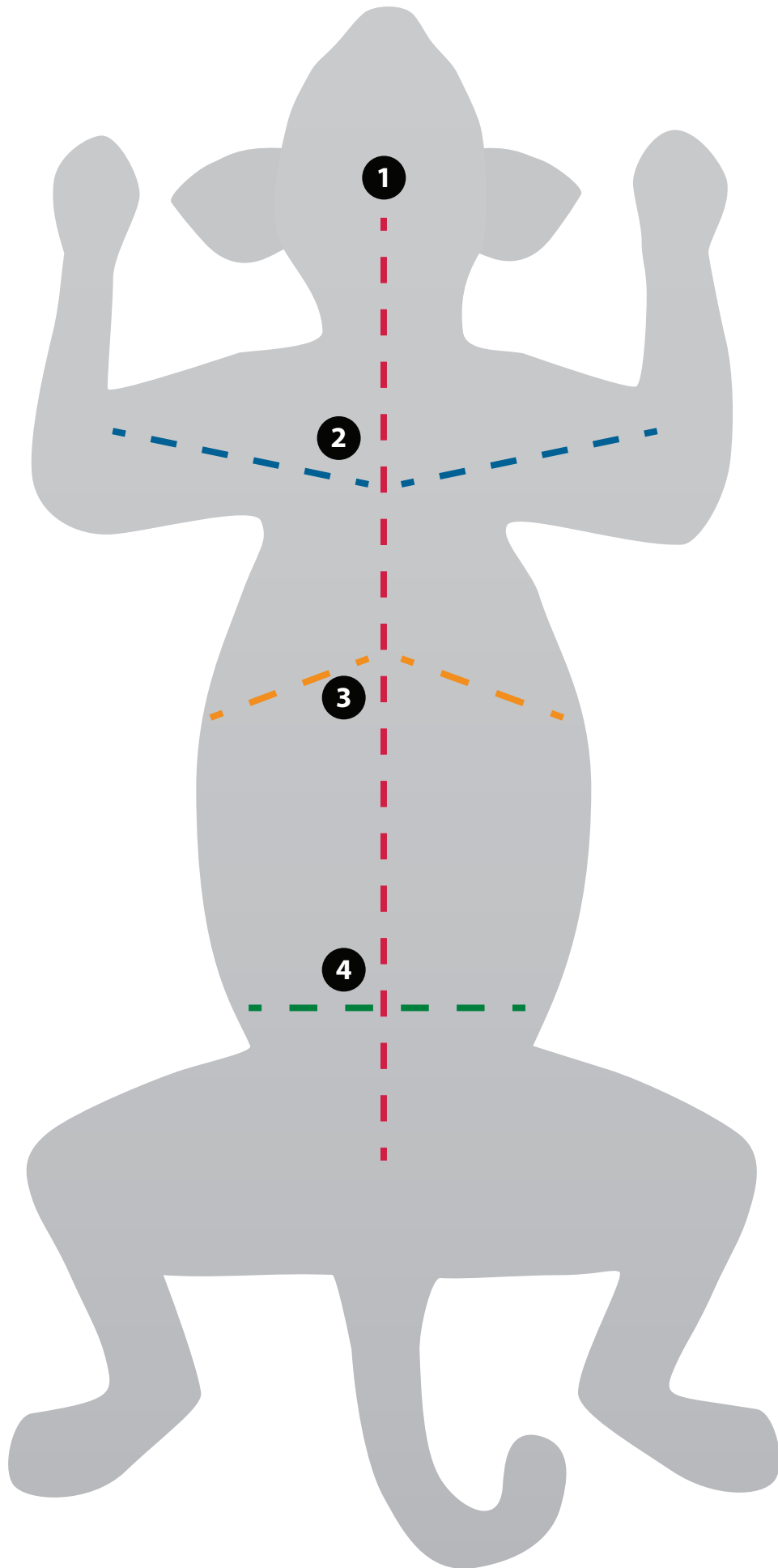

Internal Organs

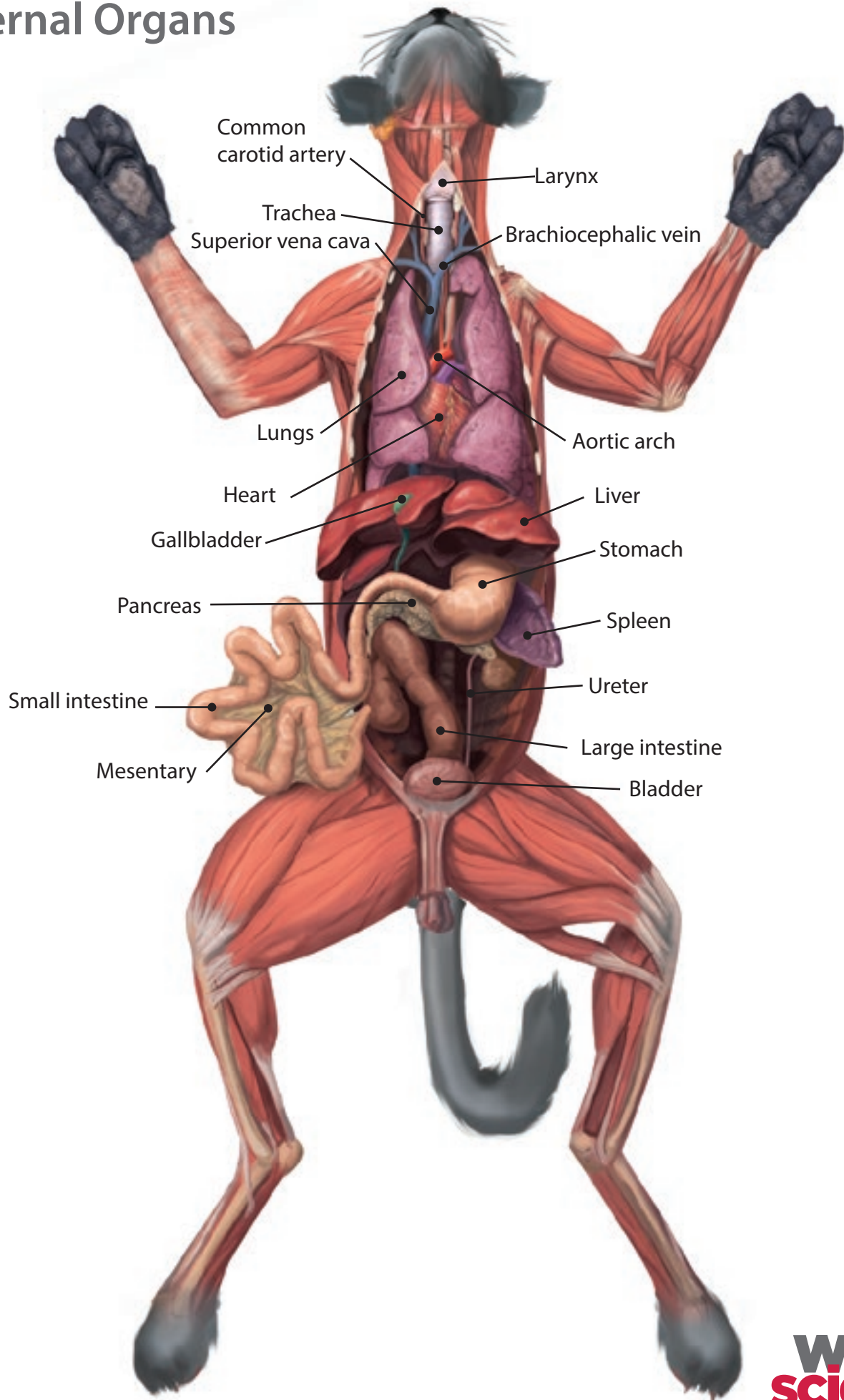

Abdominal Organs

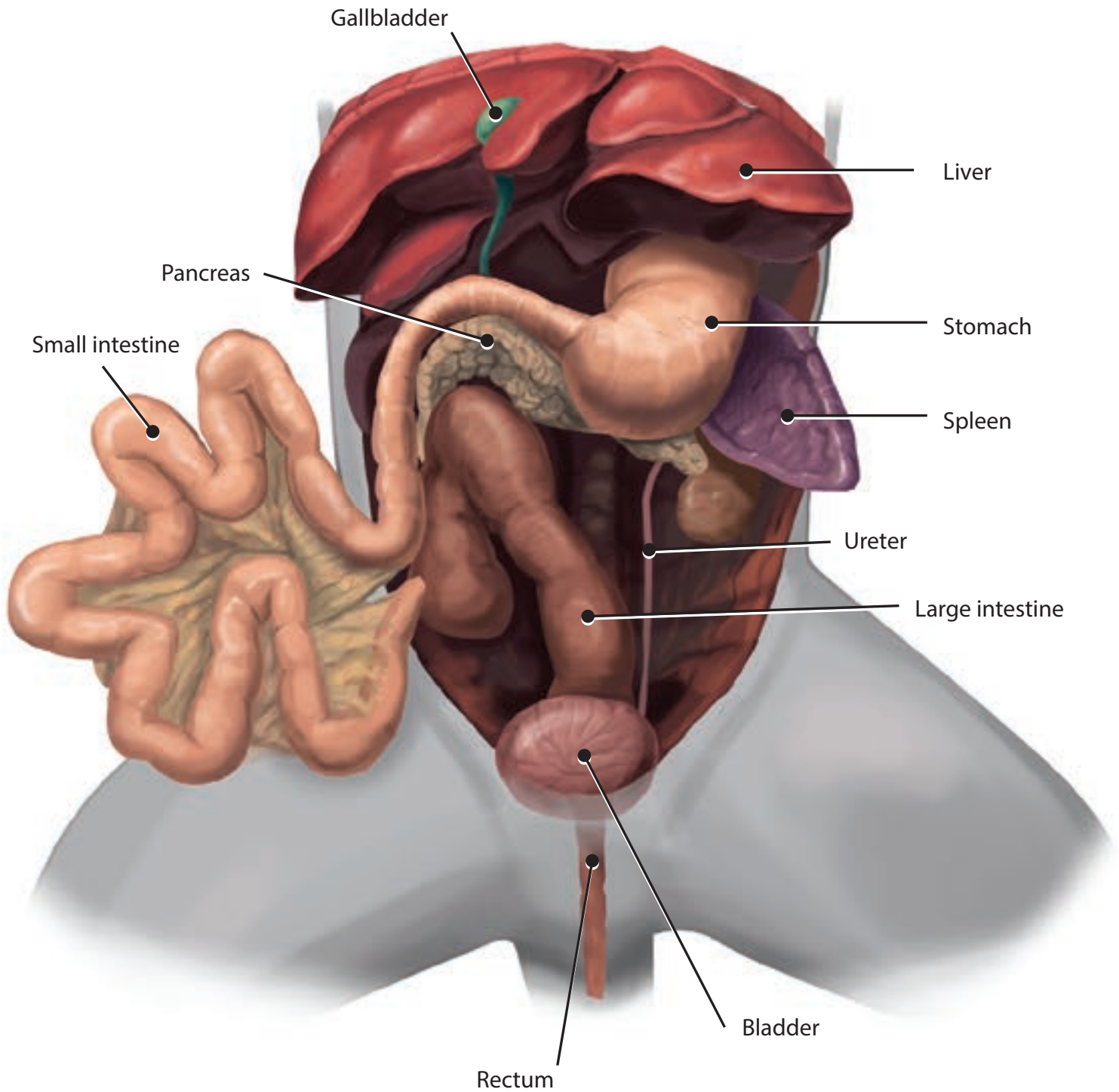

Urogenital System

Male



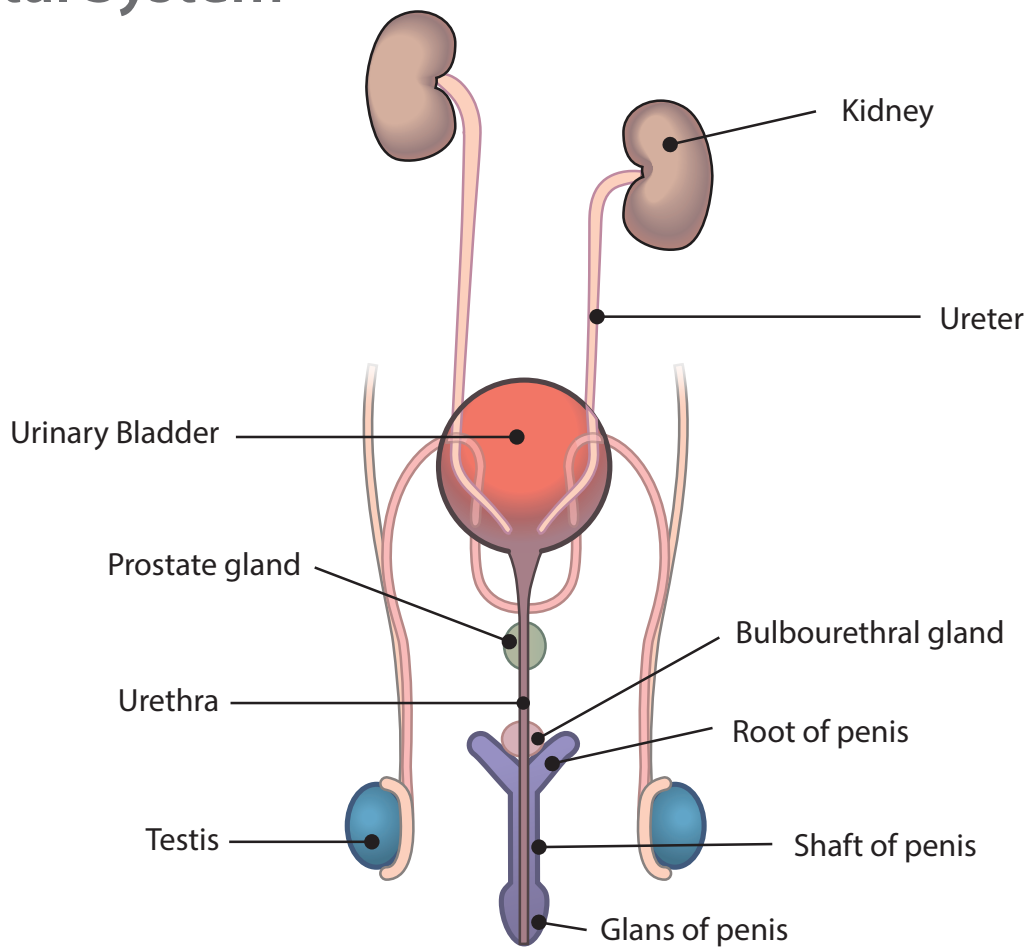

Female



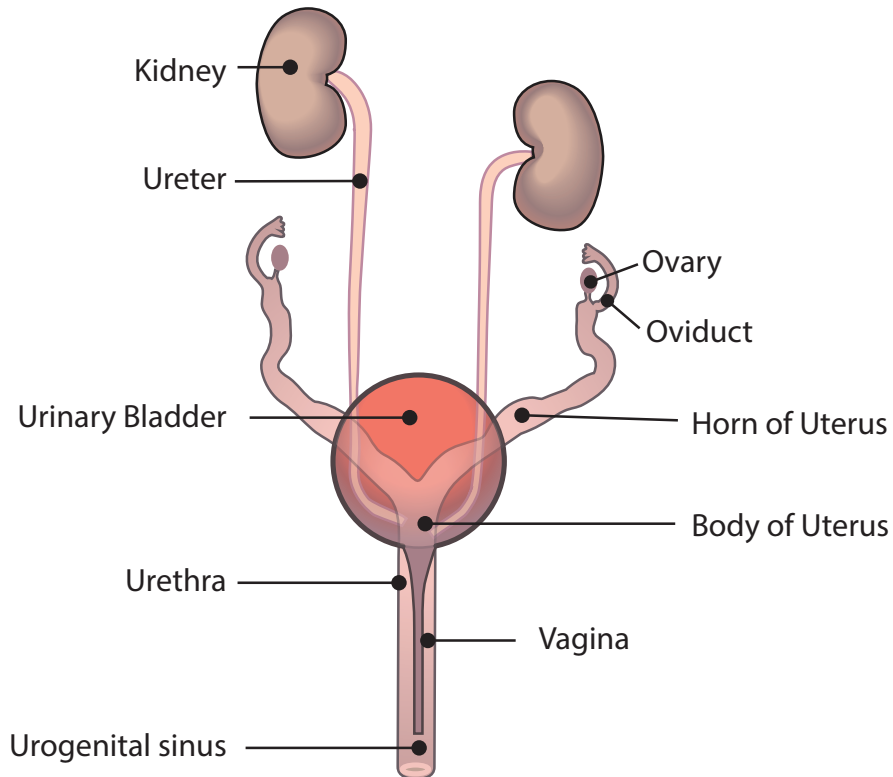

Lungs and Heart

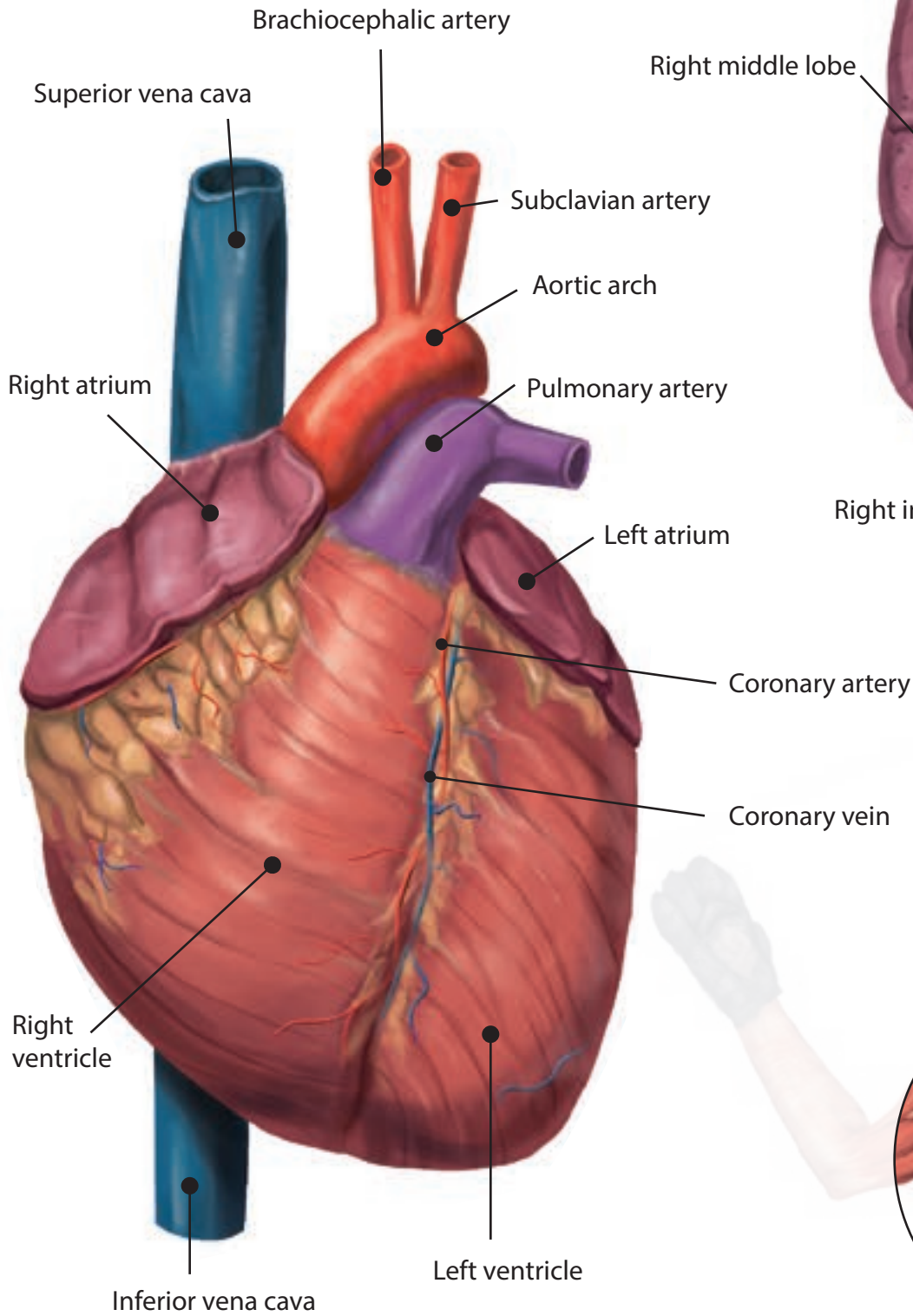

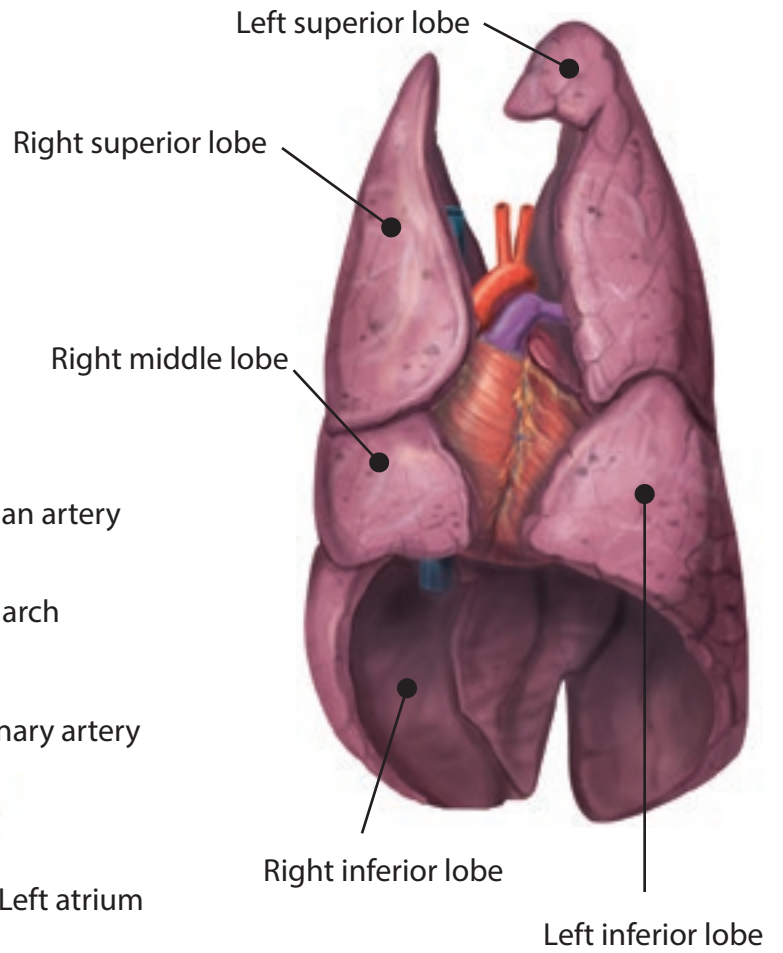

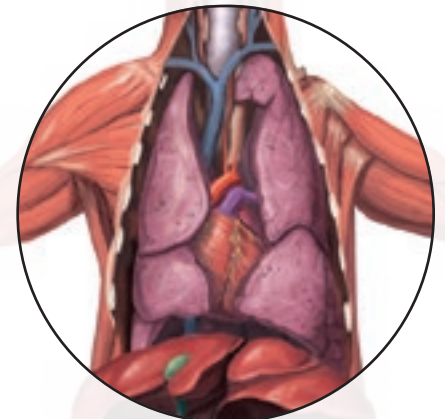

Arteries and Veins

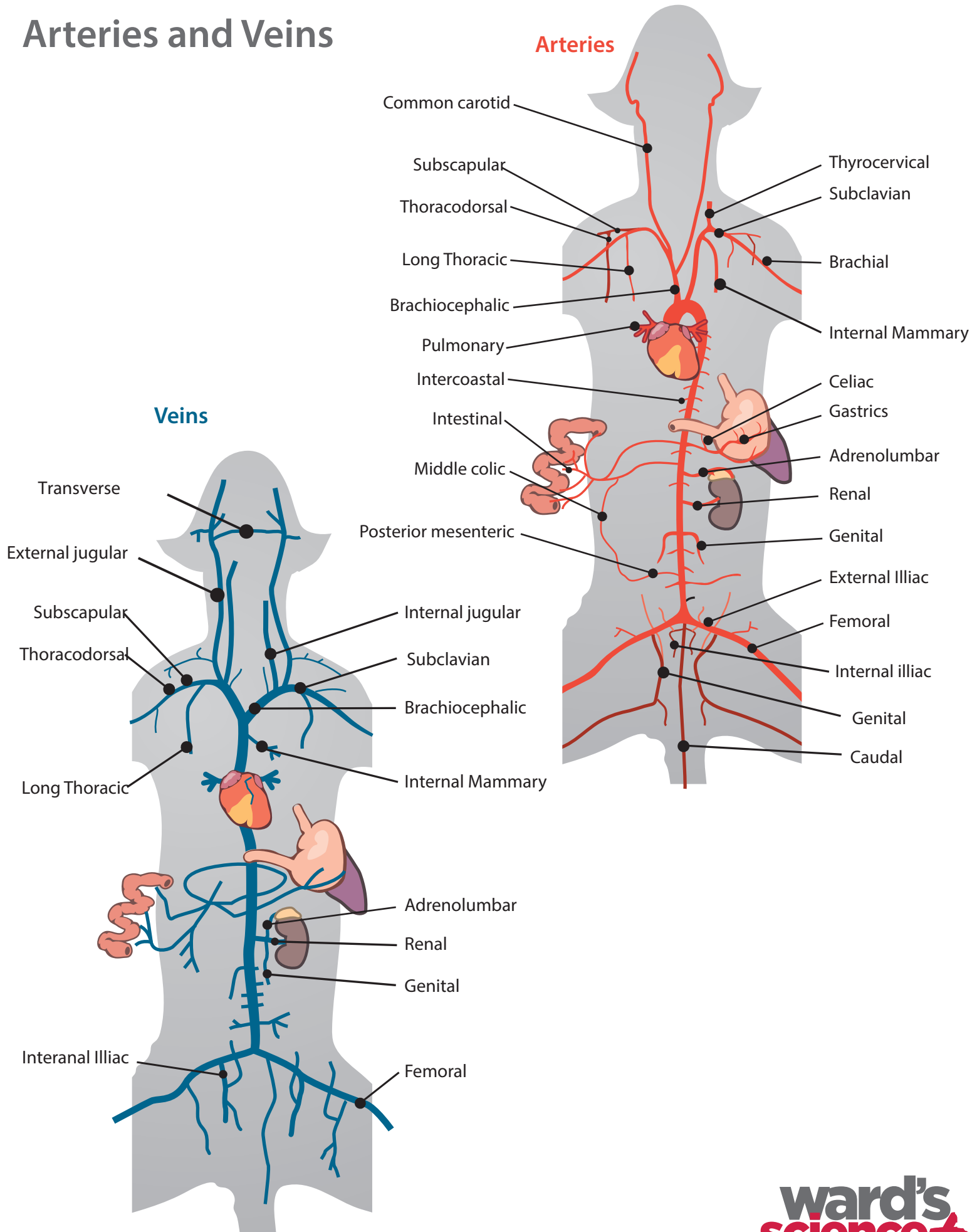

Central Nervous System

Ventral view



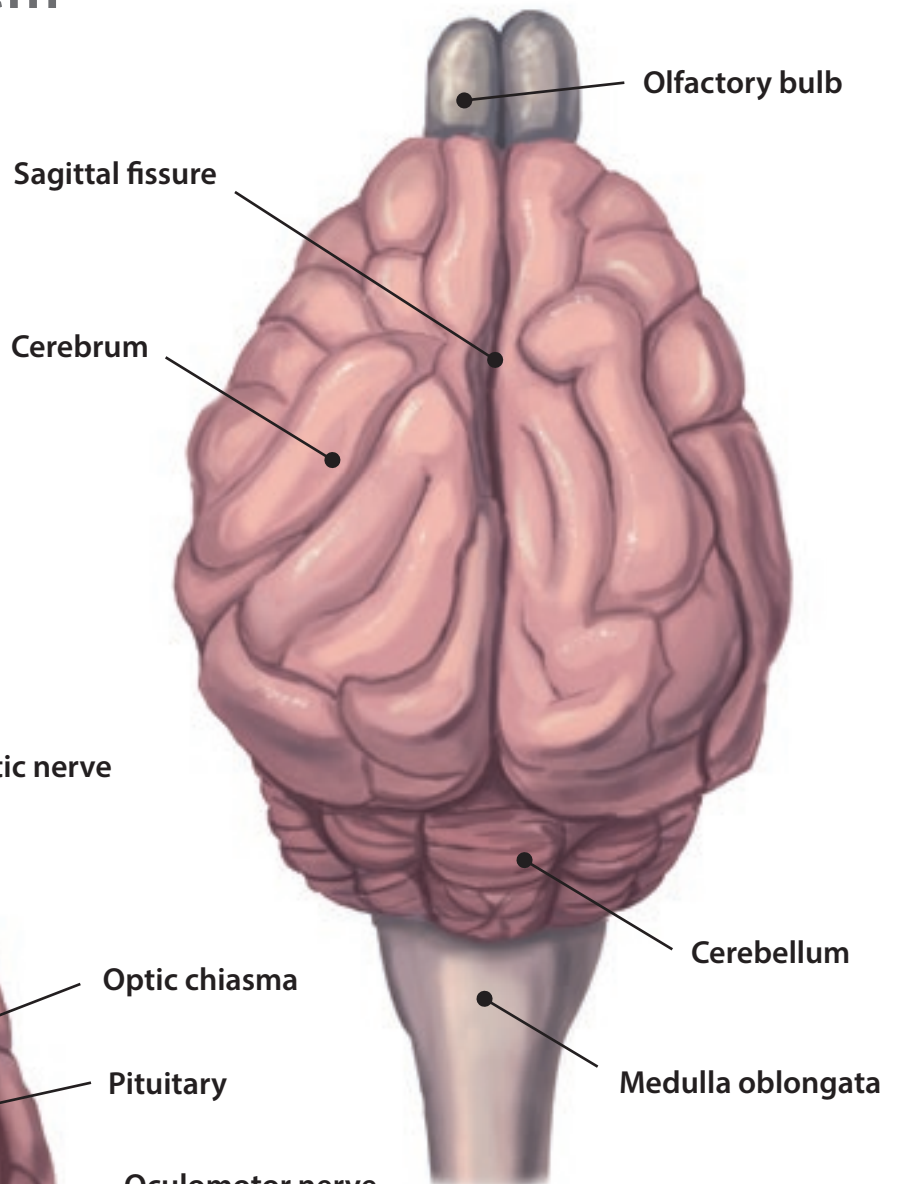

Dorsal view



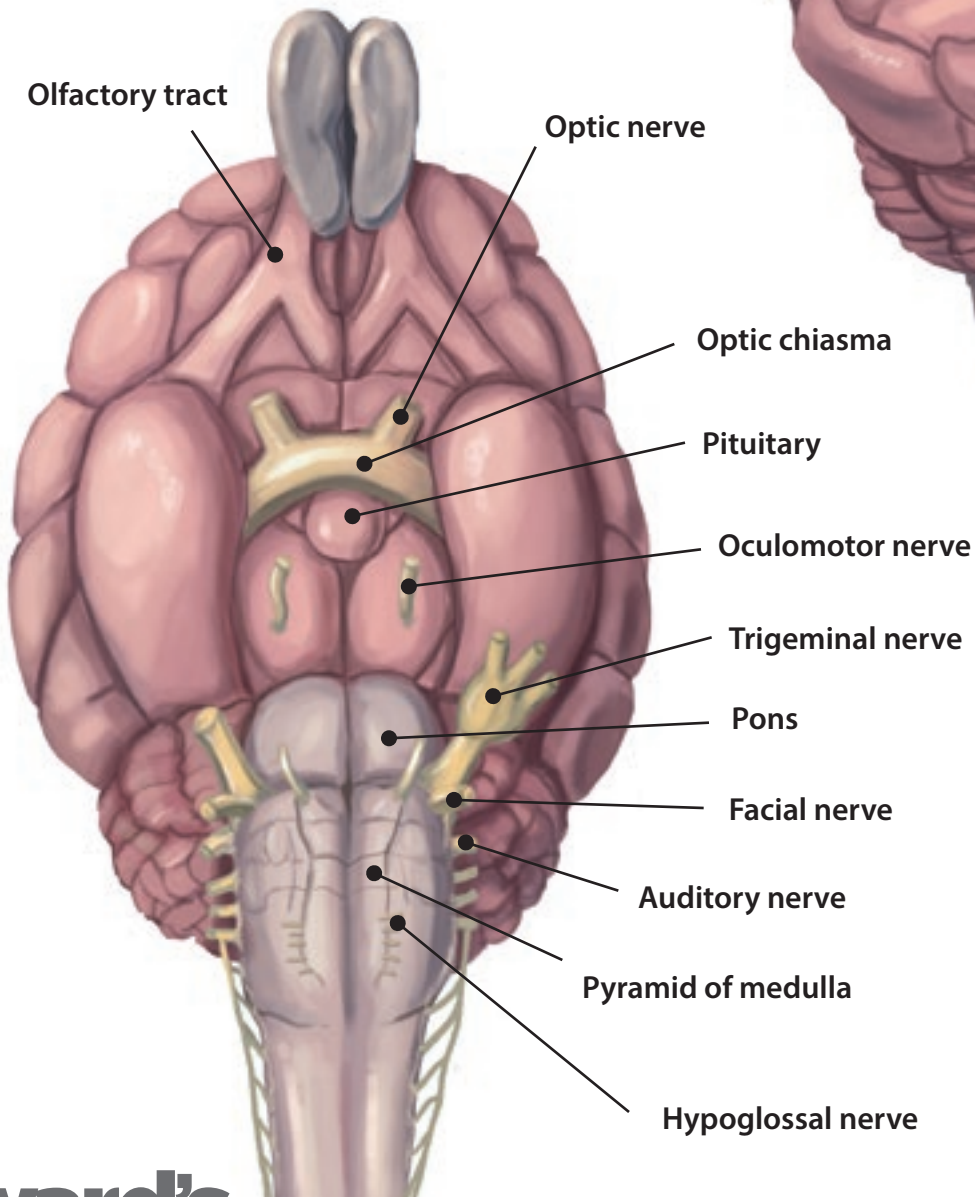

Skeletal System



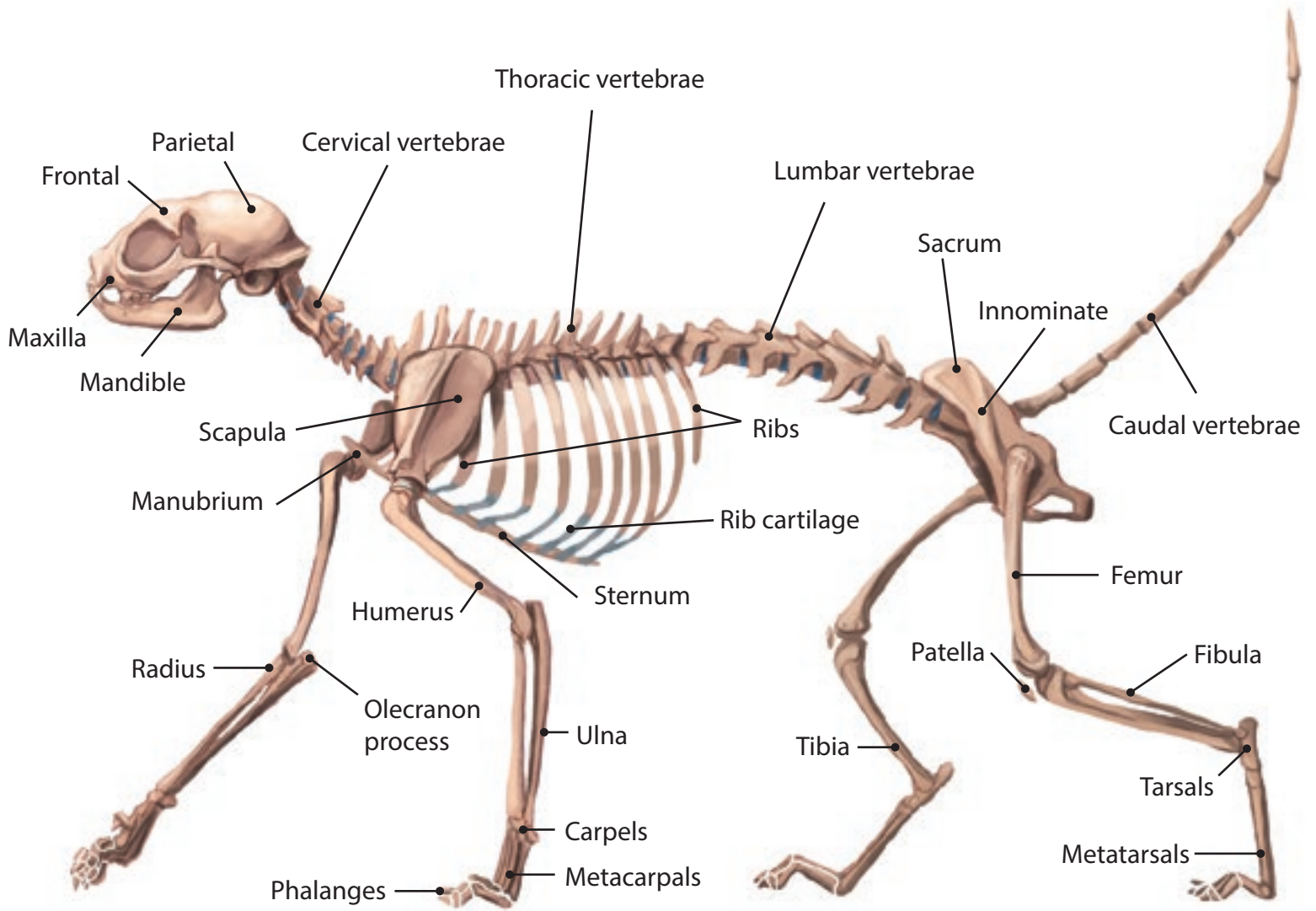

Quiz | Abdominal Organs



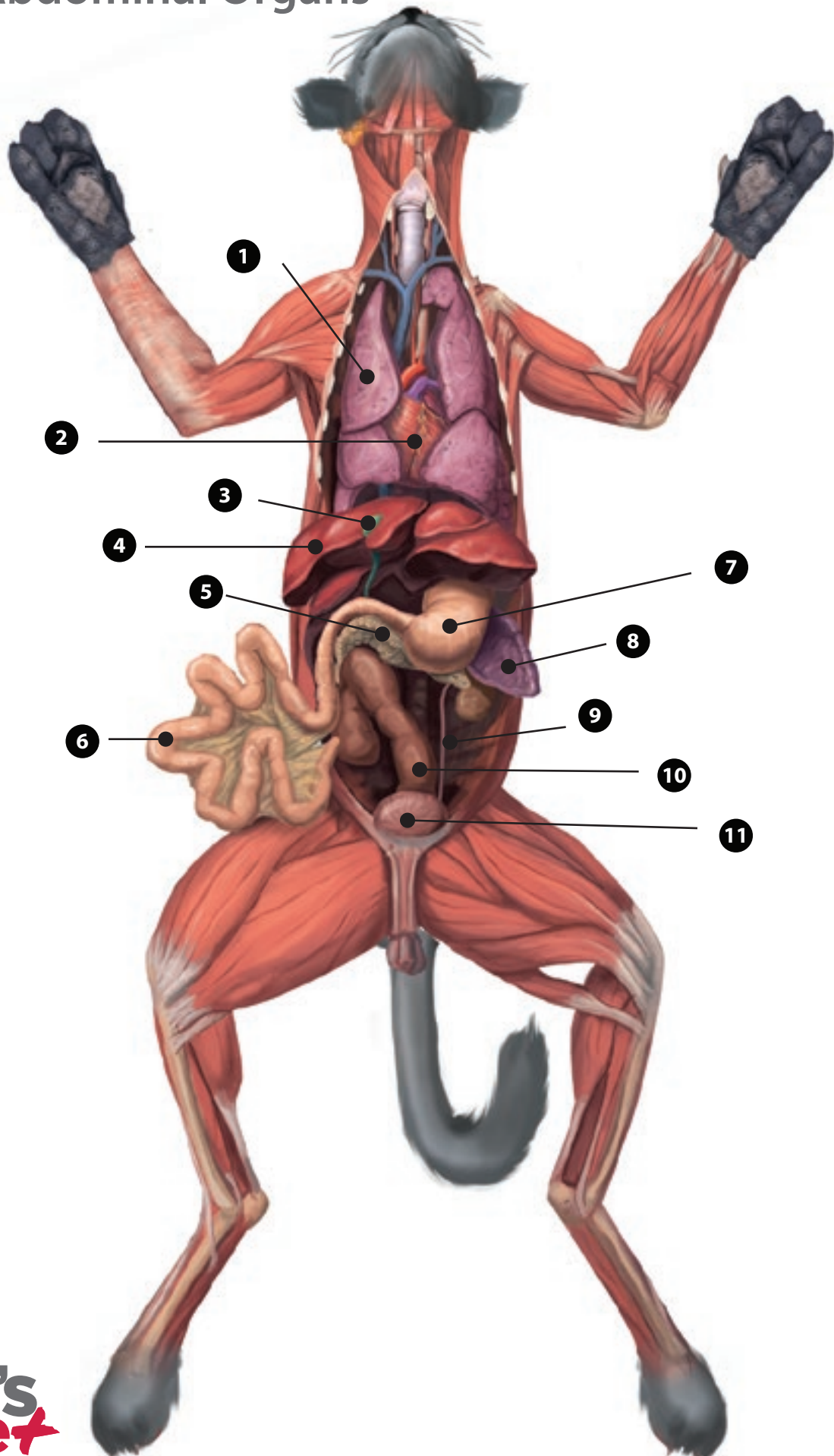

Quiz | Ventral Muscles



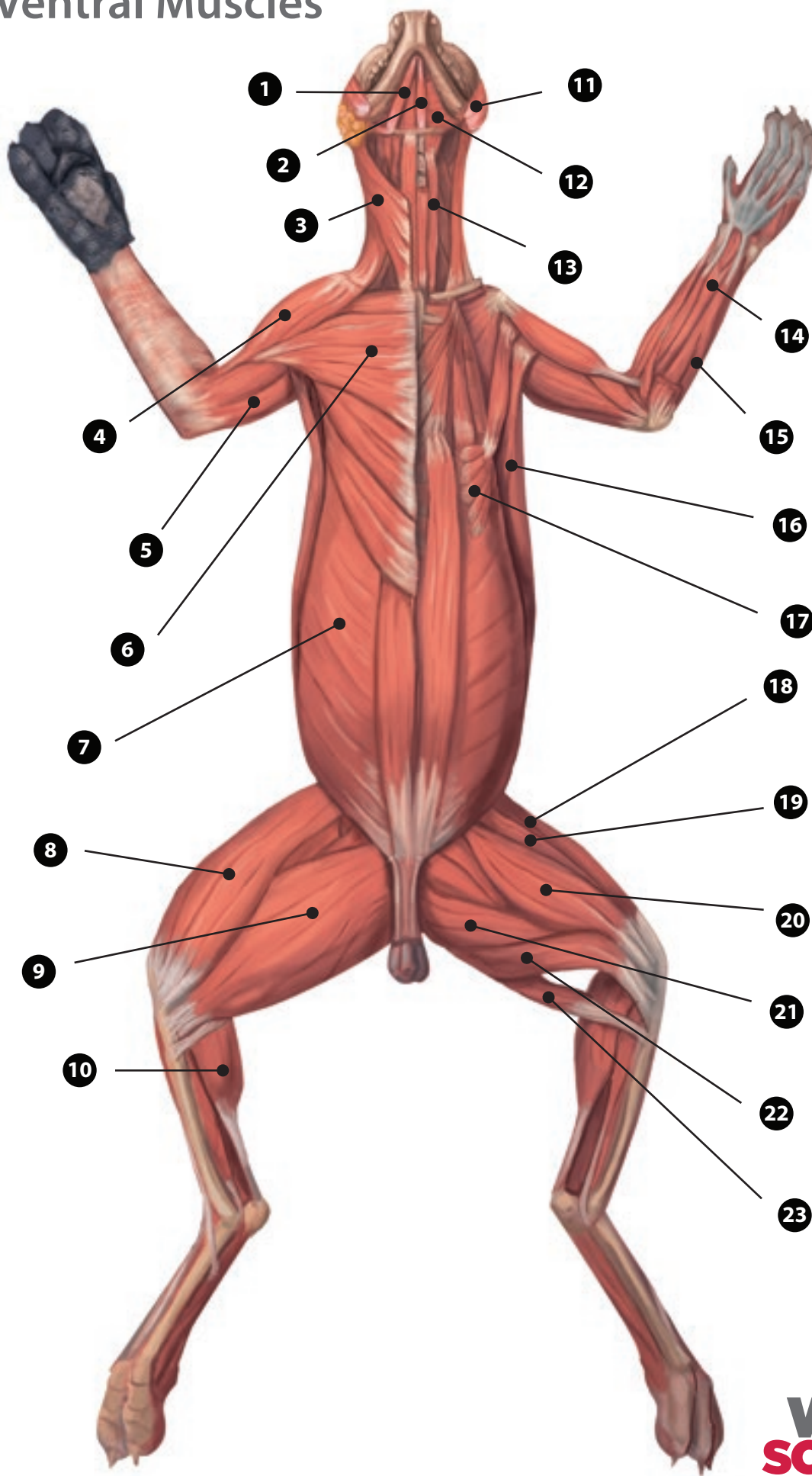

Quiz | Answer Key

Internal Organs

1. Lungs
2. Heart
3. Gallbladder
4. Liver
5. Pancreas
6. Small intestine
7. Stomach
8. Spleen
9. Ureter
10. Large intestine
11. Bladder

Muscles (ventral)

1. Digastric
2. Geniohyoid
3. Sternomastoid
4. Pectoantebrachialis
5. Tensor fasciae antebrachii
6. Superficial pectoralis
7. External oblique
8. Sartorius
9. Gracilis
10. Gastrocnemius
11. Masseter
12. Mylohyoid
13. Sternohyoid
14. Palmaris longus
15. Flexor carpi ulnaris
16. Latissimus dorsi
17. Anterior serratus
18. Vastus lateralis
19. Rectus femoris
20. Vastus medialis
21. Adductor femoris
22. Semimembranosus
23. Semitendinosus