Endoscopic Cubital Tunnel Release

Neil G. Harness, MD

Kaiser Permanente Orange County

University of California Irvine

Surgical Principles

- Release all possible compression sites
- Preserve the vascularity of the ulnar nerve
- Allow early mobilization of the elbow

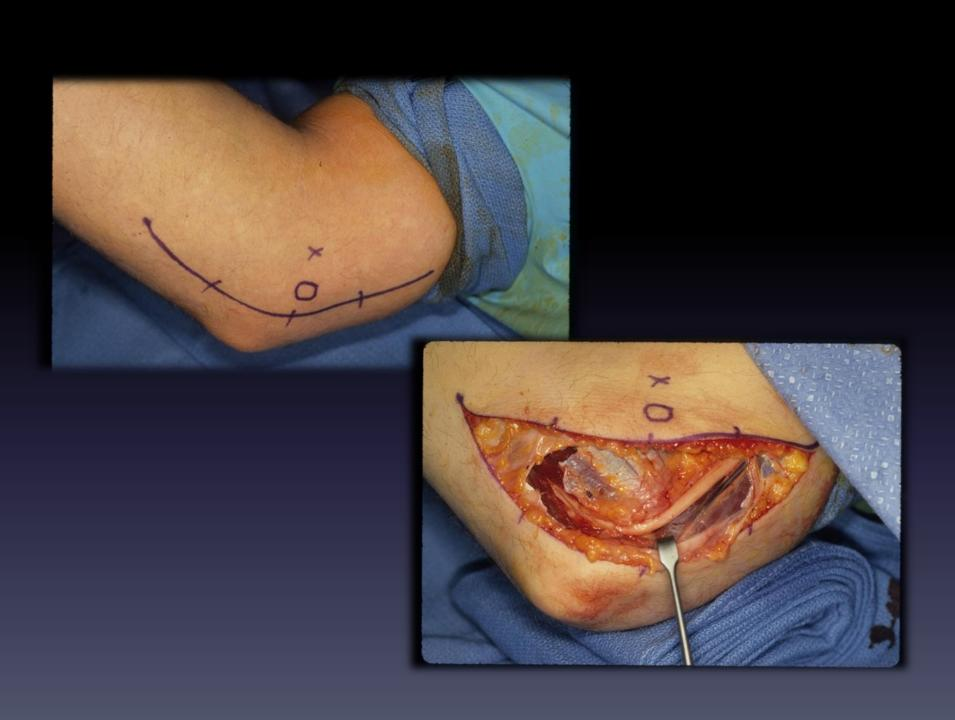

Minimal Invasion...



Minimally Invasive Surgery

- Google Search
 - "Minimally Invasive Surgery"
 - Over 20 million results
 - "Minimally Invasive Cubital tunnel surgery"
 - Over 33,000 results

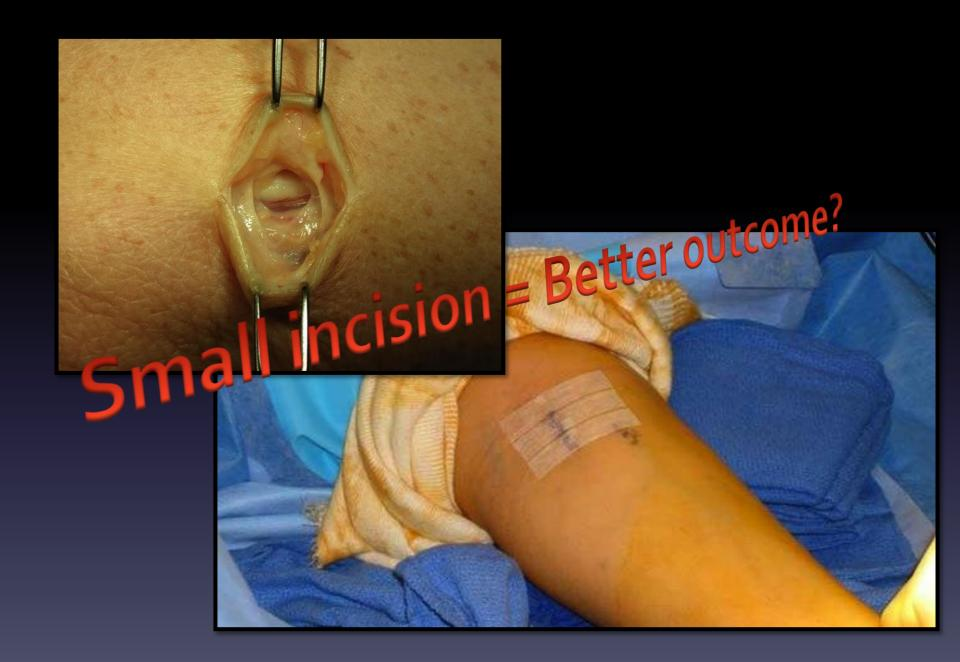

Where's the evidence?

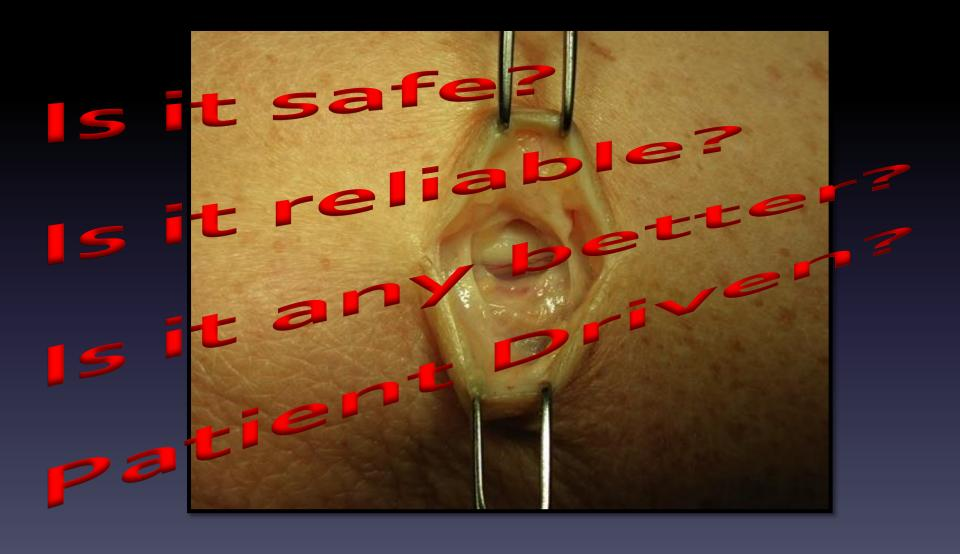

Endoscopic Cubital Tunnel release

 "It is a patient driven procedure that is performed through a smaller incision, is less invasive, and results in faster recovery time."

Tyson K. Cobb, MD

Is this the right thing to do?



Points of compression

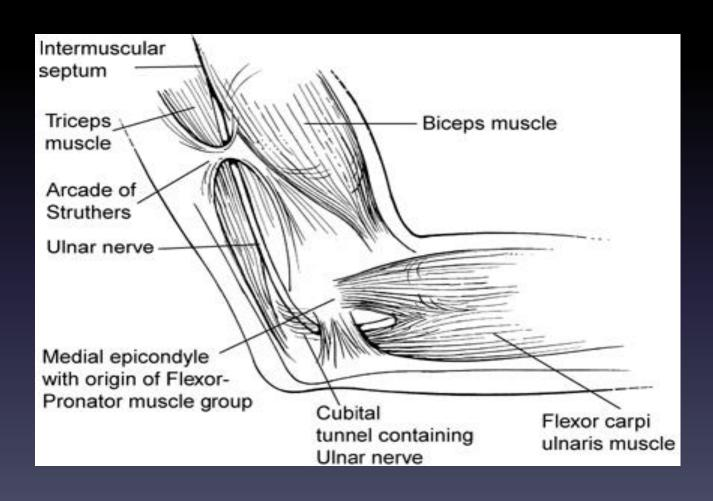

Cubital Tunnel Syndrome

Bradley A. Palmer, MD, Thomas B. Hughes, MD J Hand Surg 2010;35A:153–163.

- 4 Prospectively Randomized controlled trials
 - In-situ vs. anterior transposition
 - Bartels et al, 2005, Biggs et al, 2006, Gervasio et al, 2005, Nabhan et al, 2005
 - No statistical difference clinical results
 - Higher complication rate with transposition

Simple Decompression Versus Anterior Subcutaneous and Submuscular Transposition of the Ulnar Nerve for Cubital Tunnel Syndrome: A Meta-Analysis

Sheina A. Macadam, MD, Rajiv Gandhi, MD, Michael Bezuhly, MD, Kelly A. Lefaivre, MD

J Hand Surg 2008;33A:1314-1324.

Anterior Transposition Compared with Simple Decompression for Treatment of Cubital Tunnel Syndrome

A Meta-Analysis of Randomized, Controlled Trials

By Michael Zlowodzki, MD, Simon Chan, MD, Mohit Bhandari, MD, MSc, Loree Kalliainen, MD, and Warren Schubert, MD

J Bone Joint Surg Am. 2007;89:2591-8

- 2 meta-analyses in-situ vs. transposition
 - Including submuscular transposition
 - No difference in reported outcomes for transposition of any type

Treatment for ulnar neuropathy at the elbow (Review)

Treatment for ulnar neuropathy at the elbow (Review)

Copyright © 2011 The Cochrane Collaboration. Published by John Wiley & Sons, Ltd.

Caliandro P, La Torre G, Padua R, Giannini F, Padua L

- 3 Studies included in meta analysis
 - 1461 papers reviewed, 6 RCTs
 - 131 pts had in-situ decompression and 130 had transposition in 3 included studies
 - 2 studies submuscular, 1 study subcutaneous
 - No difference in NCV's or clinical resolution between methods

Why Endoscopic?

- Endoscopic allows for a extended in-situ release with smaller incision and potential quicker return to function
- Concerns
 - Technically demanding
 - Have all points of compression been released adequately?
 - Possible injury to ulnar nerve, cutaneous sensory branches, crossing vessels.

Endoscopic Cubital Tunnel Release

- 2 different surgical approaches
 - Cannulated push cut
 - EndoRelease (Integra), Clear Cannula (AM Surgical),
 Segway (Double barrel design)
 - Direct dissection
 - Storz (Hoffman)

Integra



Storz



Indications

 Persistent symptoms despite appropriate course of non-operative management

Contraindications

- Masses or space occupying lesions
- Severe elbow contractures requiring release
- Symptomatic subluxation of the ulnar nerve
- Prior ulnar nerve surgery
- Prior transposition
- Prior elbow trauma with scarred and adherent nerve
- Limited external rotation of the shoulder

Technique

- Plexus block or general anesthesia
- Incision 15-20 mm long along retrocondylar groove
- Cubital tunnel retinaculum incised allowing direct visualization of the ulnar nerve

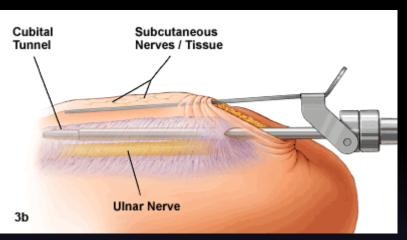

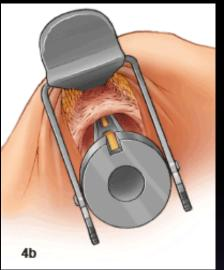

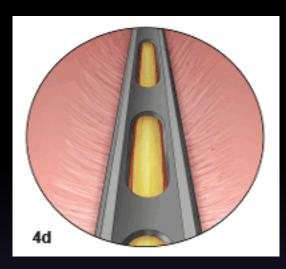

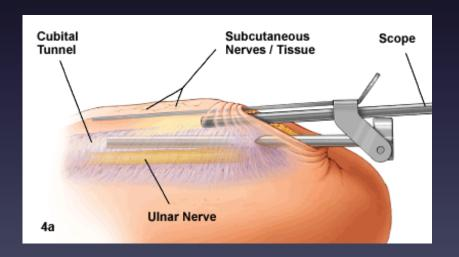

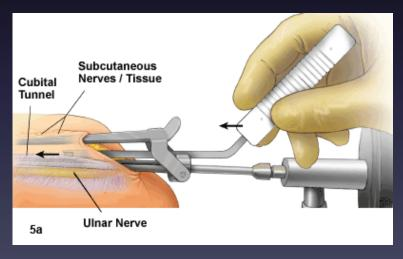

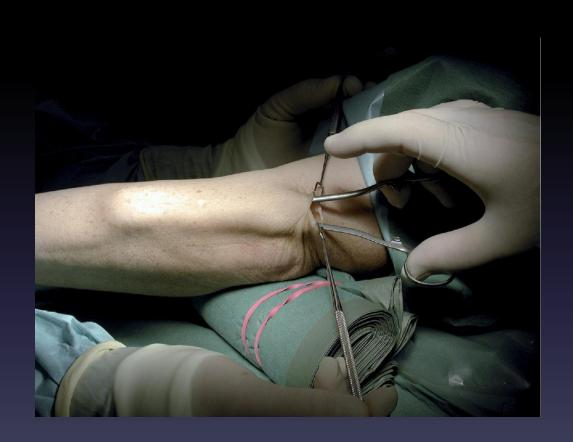

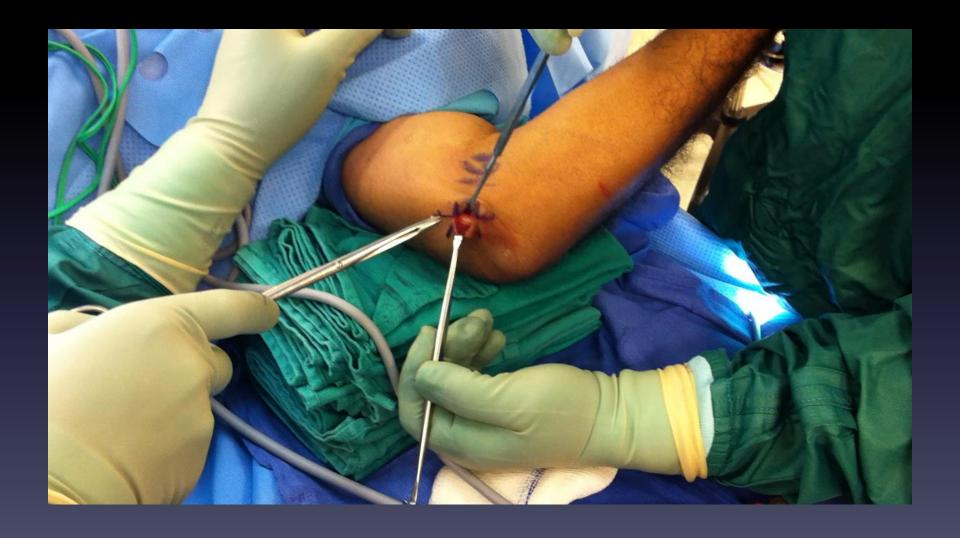

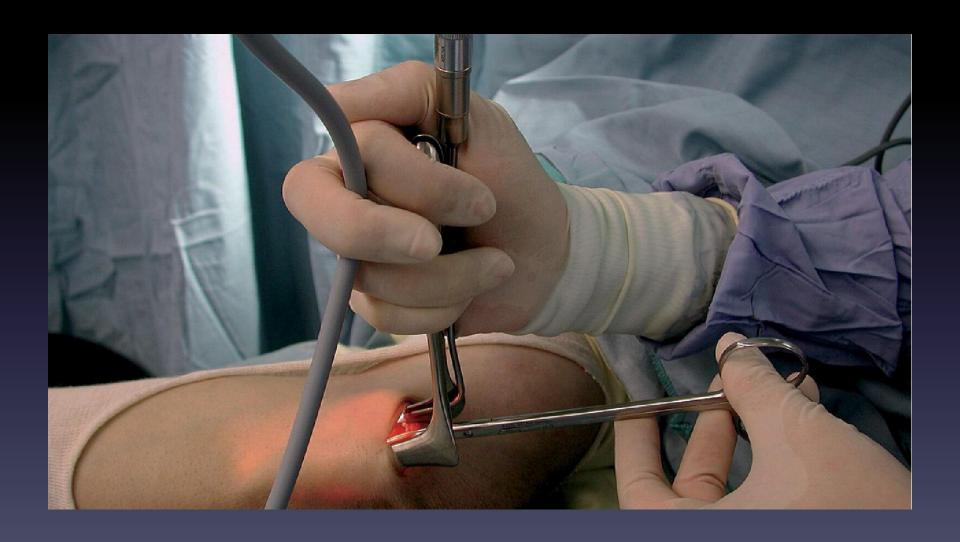

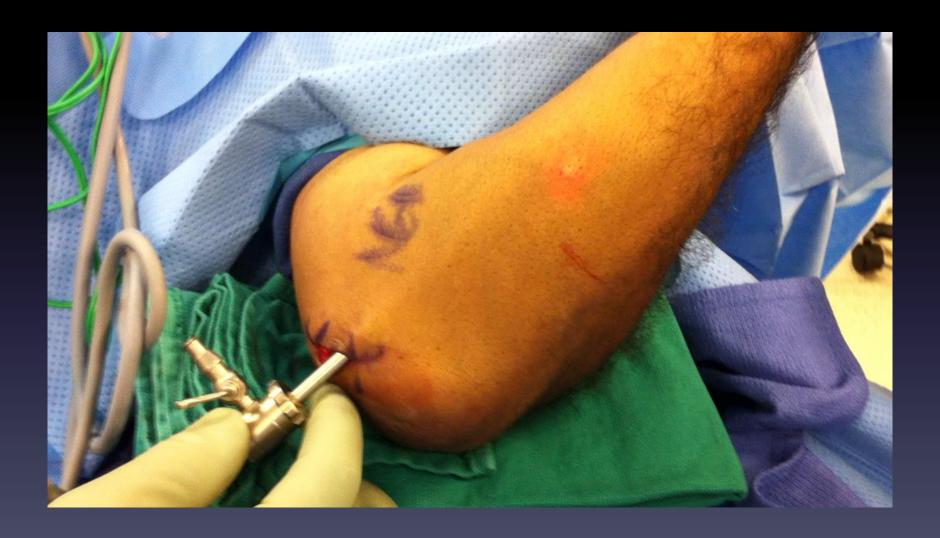

Leading edge of Osborne's Ligament

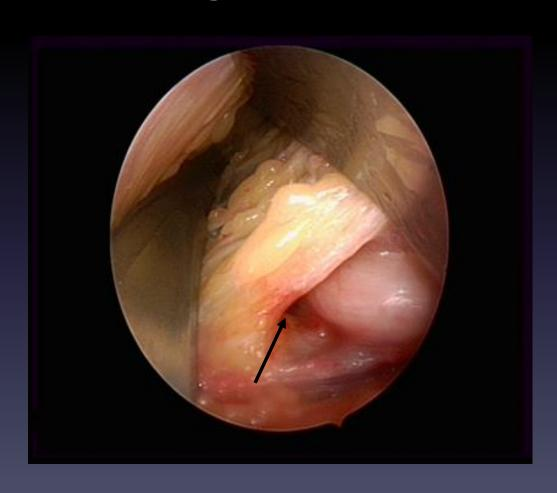

Releasing Osborne's Ligament

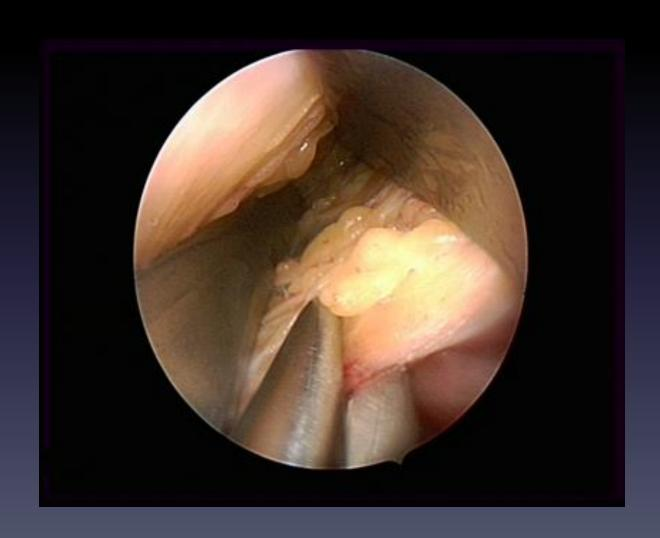

FCU Fascia

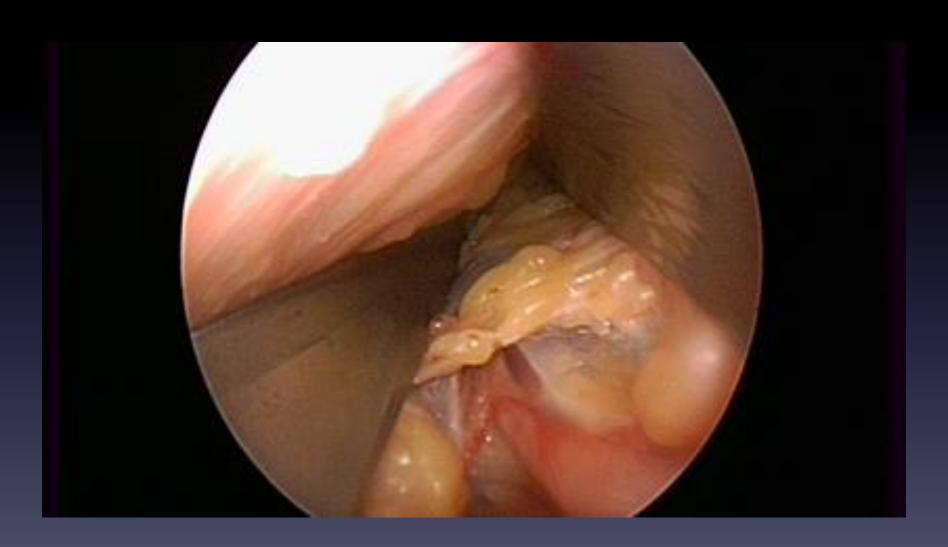

FCU Fascia released

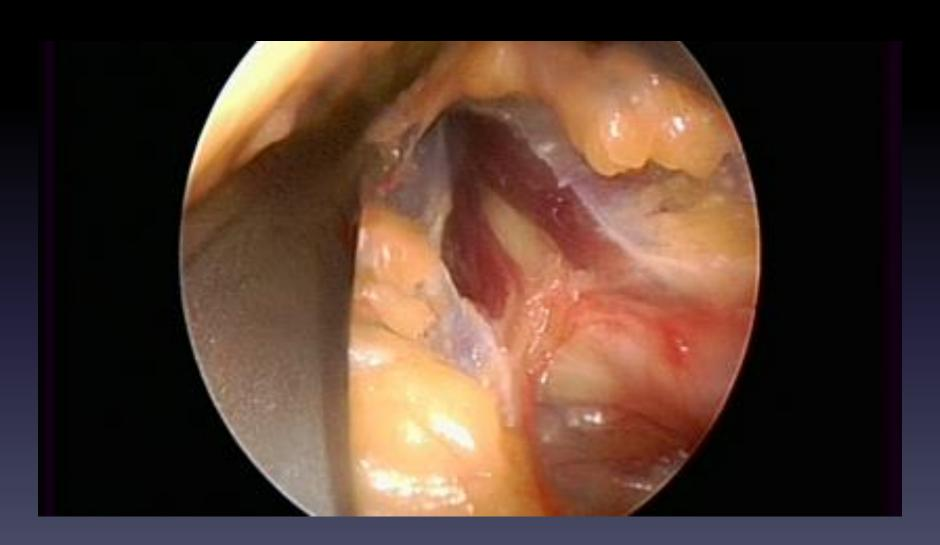

1st fibrous arcade

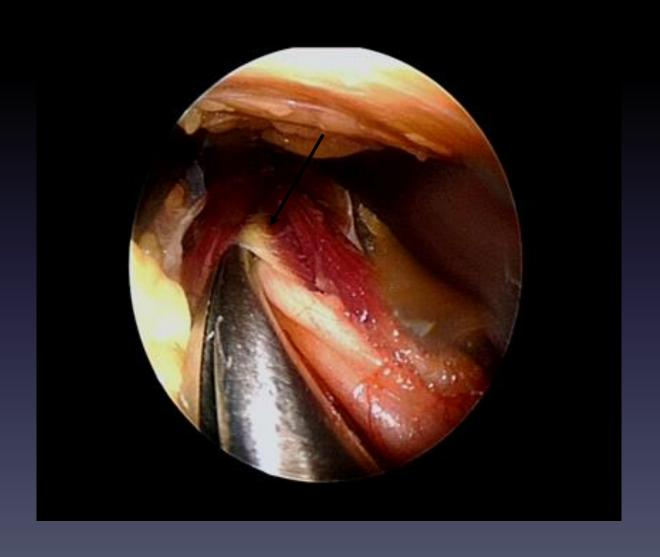

Distal release

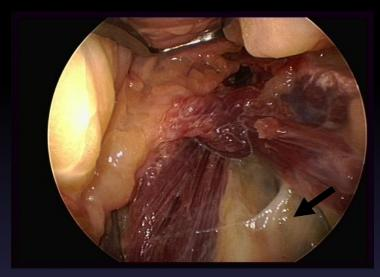

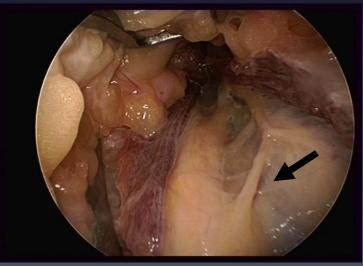

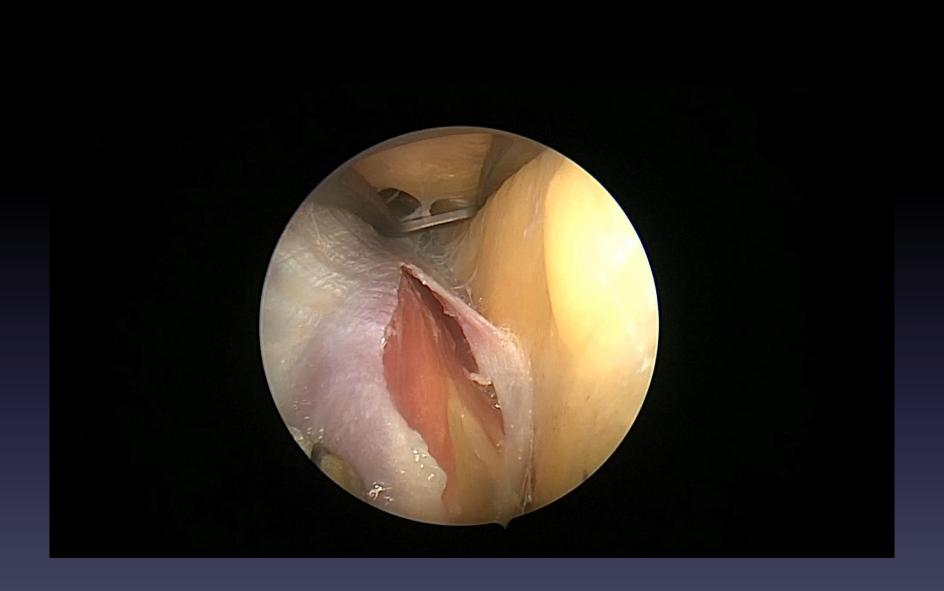

Surgical Pearls

- Release of the submuscular membrane
 - Thickened fibrous bands at 3, 5 and 7 cm distal to the retrocondylar groove
 - Avoid muscle branches to FCU
- Place arm on bump to elevate
- Use slightly larger incision for first few cases
- Use the hooded speculum as a dissector

Surgical Pearls

- Adipose tissue (Proximally)
 - Makes visualization difficult
 - Avoid creating multiple layers
 - Use of speculum simultaneously with arthroscope with rounded dissector
- Use 20 gauge Angiocath though skin placed adjacent to ulnar nerve to deliver Marcaine at end of case

The evidence

- Tsai, et al JHS 1999
 - 76 patients (85 elbows)
- Hoffman, JHS Br 2006
 - 76 nerves in 75 patients
- Ahcan and Zorman, JHS 2007
 - 36 patients

Patient-Rated Outcome of Ulnar Nerve Decompression: A Comparison of Endoscopic and Open In Situ Decompression

Adam C. Watts, MBBS, Gregory I. Bain, MD, PhD

J Hand Surg 2009;34A:1492–1498.

34 patients

- Retrospective, 12 month follow up
- Equivalent results
- Less pain and higher satisfaction with endoscopic group
- Higher complication rate in open group (11% vs 40%) –
 includes scar tenderness and numbness at the elbow

The Evidence

- 3 Technique papers
 - Hoffman
 - Mirza
 - Cobb

Potential complications

- Injury to branches of the medial antebrachial cutaneous nerve
- Injury to the ulnar nerve
- Hematoma (most common, Cobb JHS 2010)
- Keloid formation
- Recurrent cubital tunnel
- Nerve instability

Post op care

- Soft dressing tegaderm and ace wrap
- Immediate range of motion allowed
- Full motion expected by first post op visit
- Most patients feel ready for return to full activities between 4-6 weeks.

Endoscopic Cubital Tunnel Release

- Two different surgical approaches
- Steep learning curve
- Potential for less post op pain and faster recovery
- Further prospective comparative studies needed.