

## Table of contents

Humerus	5
Radius	9
Ulna	13
Femur	17
Tibia	21
Fibula	25
Malleolar segment	25
Coding—bone and location	28
Alphanumeric structure of the AO/OTA classification	29
Definitions of fracture types for long-bone fractures in adults	30
Describing the fracture morphology— types of end-segment fractures	32
Describing the fracture morphology— types of diaphyseal fractures	34
Universal modifiers	36
Qualifications	38
Reference	39

This PDF version has been formatted for personal use.

To order the high-quality printed version of the booklet,  
please contact us at: [publishing@aofoundation.org](mailto:publishing@aofoundation.org)

# AO/OTA Fracture and Dislocation Classification

Introduction to the classification of long-bone fractures



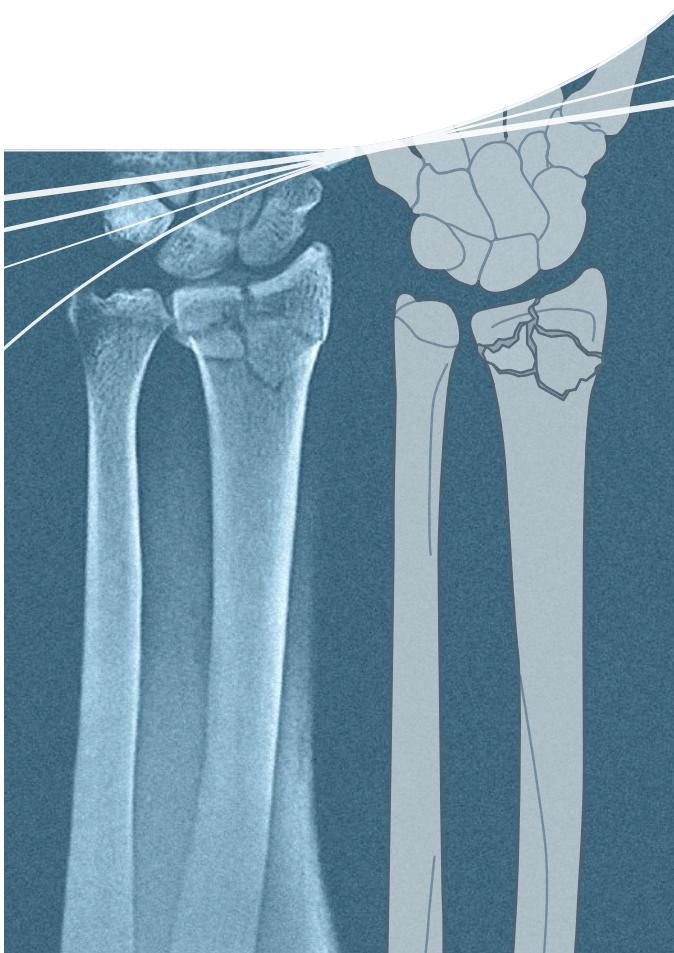

## Humerus

### 11 Proximal end segment

#### 11A Extraarticular, unifocal, 2-part

- 11A1 Tuberosity
- 11A2 Surgical neck
- 11A3 Vertical

#### 11B Extraarticular, bifocal, 3-part

- 11B1 Surgical neck

#### 11C Articular or 4-part

- 11C1 Anatomical neck
- 11C3 Anatomical neck associated with metaphyseal fracture



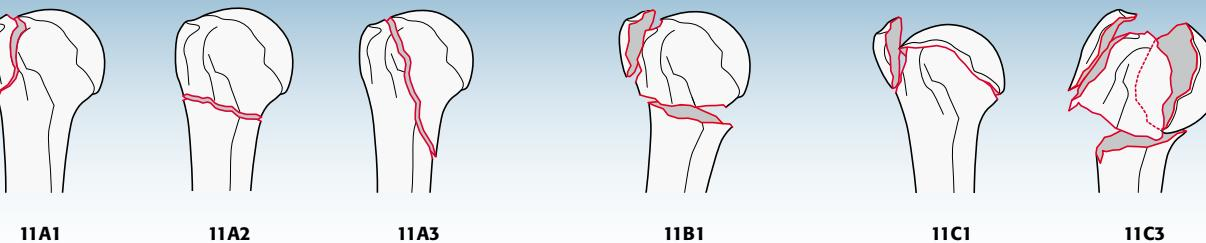

### 12 Diaphyseal segment

#### 12A Simple

- 12A1\* Spiral
- 12A2\* Oblique ( $\geq 30^\circ$ )
- 12A3\* Transverse ( $< 30^\circ$ )

#### 12B Wedge

- 12B2\* Intact wedge
- 12B3\* Fragmentary wedge

#### 12C Multifragmentary

- 12C2\* Intact segmental
- 12C3\* Fragmentary segmental

\* Qualifications:

12A and 12B: a Proximal 1/3, b Middle 1/3, c Distal 1/3

12C: i Proximal diaphyseal-metaphyseal, j Pure diaphyseal, k Distal diaphyseal-metaphyseal



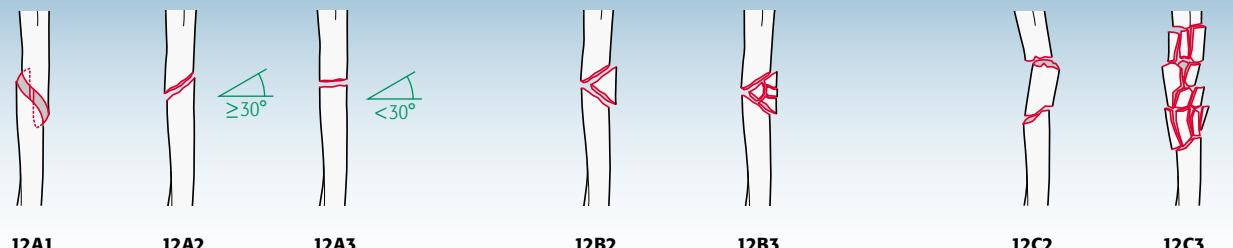

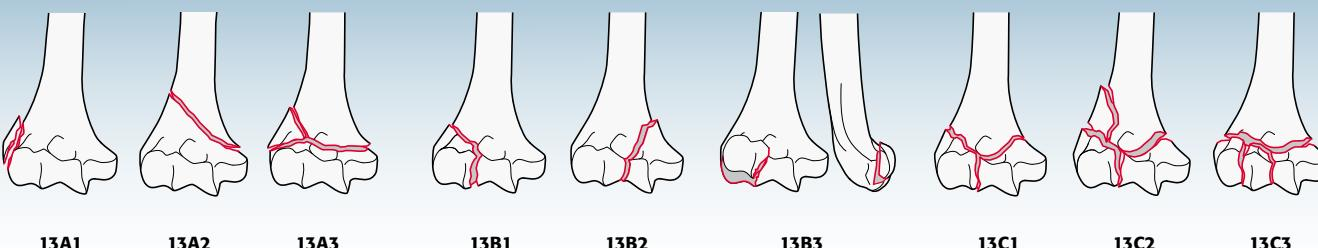

### 13 Distal end segment

#### 13A Extraarticular

- 13A1 Avulsion
- 13A2 Simple
- 13A3 Wedge or multifragmentary

#### 13B Partial articular

- 13B1 Lateral sagittal
- 13B2 Medial sagittal
- 13B3 Frontal/coronal plane

#### 13C Complete articular

- 13C1 Simple articular, simple metaphyseal
- 13C2 Simple articular, wedge or multifragmentary metaphyseal
- 13C3 Multifragmentary articular, wedge or multifragmentary metaphyseal

## Radius

### 2R1 Proximal end segment

#### 2R1A Extraarticular

- 2R1A1 Avulsion of bicipital tuberosity
- 2R1A2 Neck, simple
- 2R1A3 Neck, multifragmentary

#### 2R1B Partial articular

- 2R1B1 Simple
- 2R1B3 Fragmentary

#### 2R1C Complete articular

- 2R1C1 Simple
- 2R1C3 Multifragmentary



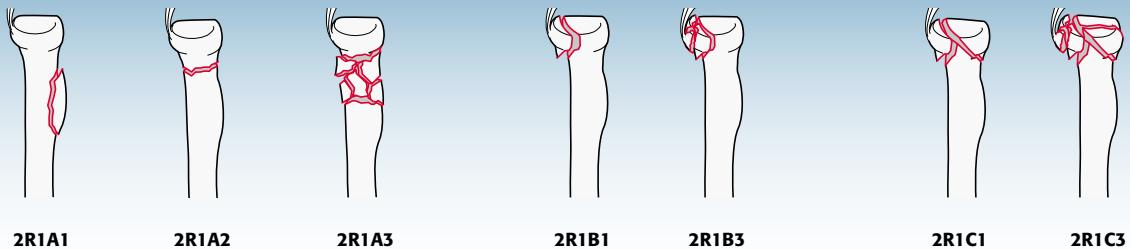

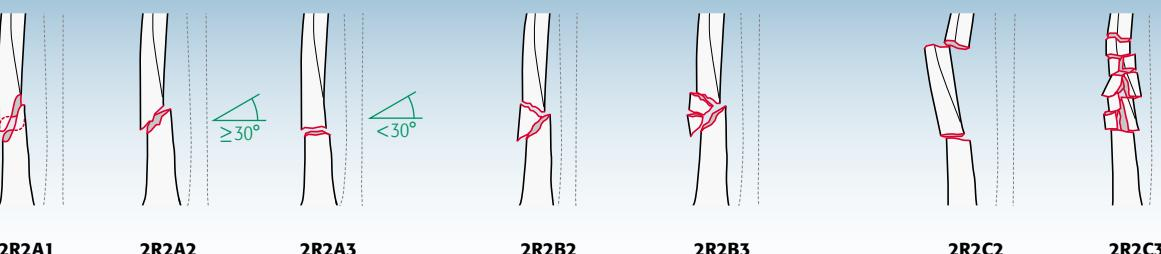

### 2R2 Diaphyseal segment

#### 2R2A Simple

- 2R2A1\* Spiral
- 2R2A2\* Oblique ( $\geq 30^\circ$ )
- 2R2A3\* Transverse ( $< 30^\circ$ )

#### 2R2B Wedge

- 2R2B2\* Intact wedge
- 2R2B3\* Fragmentary wedge

#### 2R2C Multifragmentary

- 2R2C2\* Intact segmental
- 2R2C3\* Fragmentary segmental

\* Qualifications:

2R2A and 2R2B: a: Proximal 1/3, b: Middle 1/3, c: Distal 1/3  
2R2C: i: Proximal diaphyseal-metaphyseal, j: Pure diaphyseal, k: Distal diaphyseal-metaphyseal



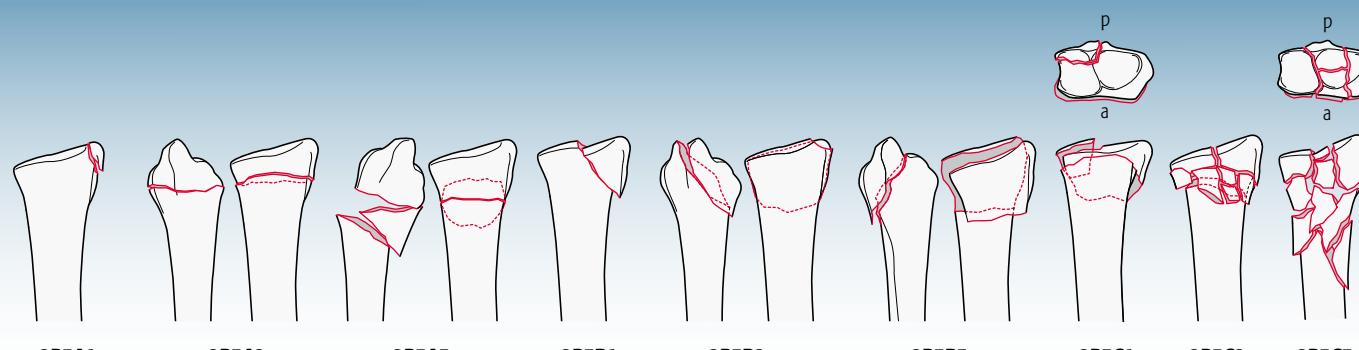

### 2R3 Distal end segment

#### 2R3A Extraarticular

- 2R3A1 Radial styloid avulsion
- 2R3A2 Simple
- 2R3A3 Wedge or multifragmentary

#### 2R3B Partial articular

- 2R3B1 Sagittal
- 2R3B2 Dorsal rim (Barton's)
- 2R3B3 Volar rim (reverse Barton's, Goyrand-Smith's II)

#### 2R3C Complete articular

- 2R3C1 Simple articular and metaphyseal
- 2R3C2 Multifragmentary metaphyseal
- 2R3C3 Multifragmentary articular, simple or multifragmentary metaphyseal

## Ulna

### 2U1 Proximal end segment

#### 2U1A Extraarticular

- 2U1A1 Avulsion of triceps insertion
- 2U1A2 Simple metaphyseal
- 2U1A3 Multifragmentary metaphyseal

#### 2U1B Partial articular

- 2U1B1\* Olecranon
- 2U1B2\* Coronoid

#### 2U1C Complete articular

- 2U1C3\* Olecranon and coronoid

\* Qualifications:

B1: d Simple, e Multifragmentary

B2: n Involving sublime facet, o Tip (avulsion), p <50%, q ≥50%

C3: d Simple, r Multifragmentary olecranon, s Multifragmentary involving coronoid process



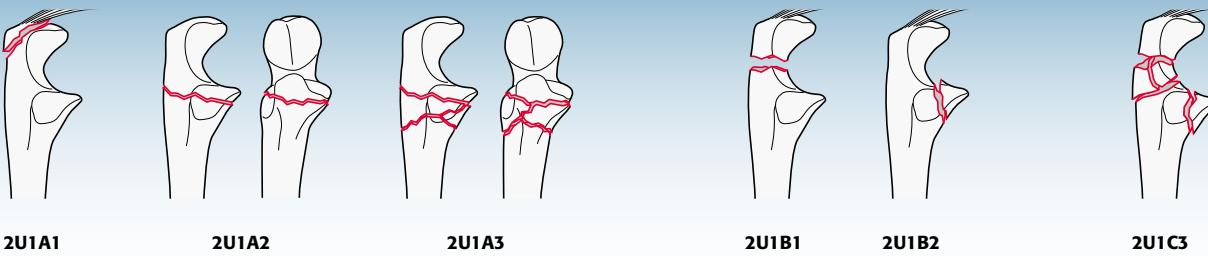

### 2U2 Diaphyseal segment

#### 2U2A Simple

- 2U2A1\* Spiral
- 2U2A2\* Oblique (≥30°)
- 2U2A3\* Transverse (<30°)

#### 2U2B Wedge

- 2U2B1\* Intact wedge
- 2U2B2\* Fragmentary wedge

#### 2U2C Multifragmentary

- 2U2C1\* Intact segmental
- 2U2C2\* Fragmentary segmental

\* Qualifications:

2U2A and 2U2B: a Proximal 1/3, b Middle 1/3, c Distal 1/3

2U2C: i Proximal diaphyseal-metaphyseal, j Pure diaphyseal, k Distal diaphyseal-metaphyseal



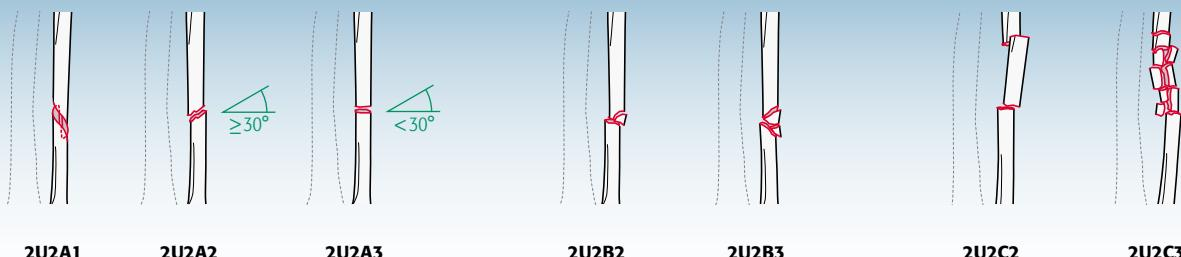

### 2U3 Distal end segment

#### 2U3A Extraarticular

- 2U3A1 Styloid process
- 2U3A2 Simple
- 2U3A3 Multifragmentary

#### 2U3B Partial articular

#### 2U3C Complete articular



## Femur

### 31 Proximal end segment

#### 31A Trochanteric region

- 31A1 Simple peritrochanteric
- 31A2 Multifragmentary peritrochanteric, lateral wall incompetent ( $\leq 20.5$  mm)
- 31A3 Intertrochanteric (reverse obliquity)

#### 31B Femoral neck

- 31B1 Subcapital
- 31B2 Transcervical
- 31B3 Basicervical

#### 31C Femoral head

- 31C1 Split
- 31C2 Depression

### 32 Diaphyseal segment

#### 32A Simple

- 32A1\* Spiral
- 32A2\* Oblique ( $\geq 30^\circ$ )
- 32A3\* Transverse ( $< 30^\circ$ )

#### 32B Wedge

- 32B2\* Intact wedge
- 32B3\* Fragmentary wedge

#### 32C Multifragmentary

- 32C2\* Intact segmental
- 32C3\* Fragmentary segmental

\* Qualifications:

32A and 32B: a Proximal 1/3, b Middle 1/3, c Distal 1/3

32C: i Proximal diaphyseal-metaphyseal, j Pure diaphyseal, k Distal diaphyseal-metaphyseal

### 33 Distal end segment

#### 33A Extraarticular

- 33A1 Avulsion
- 33A2 Simple
- 33A3 Wedge or multifragmentary

#### 33B Partial articular

- 33B1 Lateral condyle, sagittal
- 33B2 Medial condyle, sagittal
- 33B3 Frontal/coronal

#### 33C Complete articular

- 33C1 Simple articular, simple metaphyseal
- 33C2 Simple articular, wedge or multifragmentary metaphyseal
- 33C3 Multifragmentary articular, simple, wedge or multifragmentary metaphyseal

## Tibia



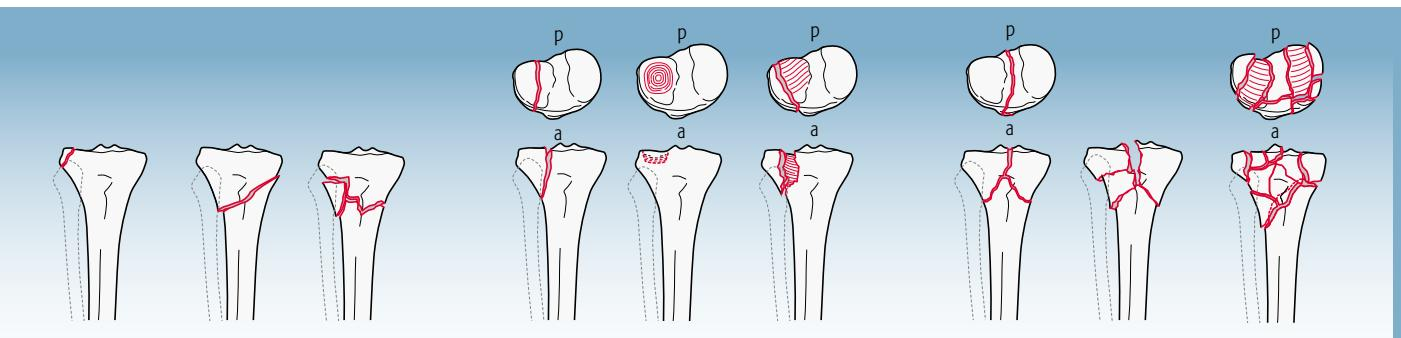

### 41 Proximal end segment

#### 41A Extraarticular

- 41A1 Avulsion
- 41A2 Simple
- 41A3 Wedge or multifragmentary

#### 41B Partial articular

- 41B1 Split
- 41B2 Depression
- 41B3 Split depression

#### 41C Complete articular

- 41C1 Simple articular, simple metaphyseal
- 41C2 Simple articular, wedge or multifragmentary metaphyseal
- 41C3 Fragmentary or multifragmentary metaphyseal



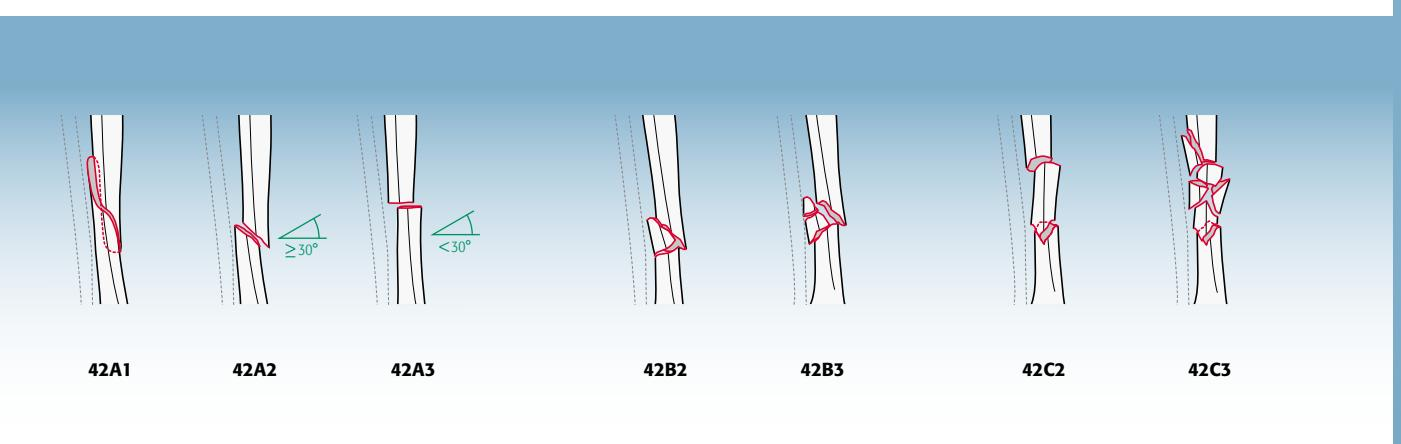

### 42 Diaphyseal segment

#### 42A Simple

- 42A1\* Spiral
- 42A2\* Oblique ( $\geq 30^\circ$ )
- 42A3\* Transverse (<30°)

#### 42B Wedge

- 42B1\* Intact wedge
- 42B3\* Fragmentary wedge

#### 42C Multifragmentary

- 42C2 Intact segmental
- 42C3\* Fragmentary segmental

\* Qualifications:

42A and 42B: a Proximal 1/3, b Middle 1/3, c Distal 1/3

42C: i Proximal diaphyseal-metaphyseal, j Pure diaphyseal, k Distal diaphyseal-metaphyseal



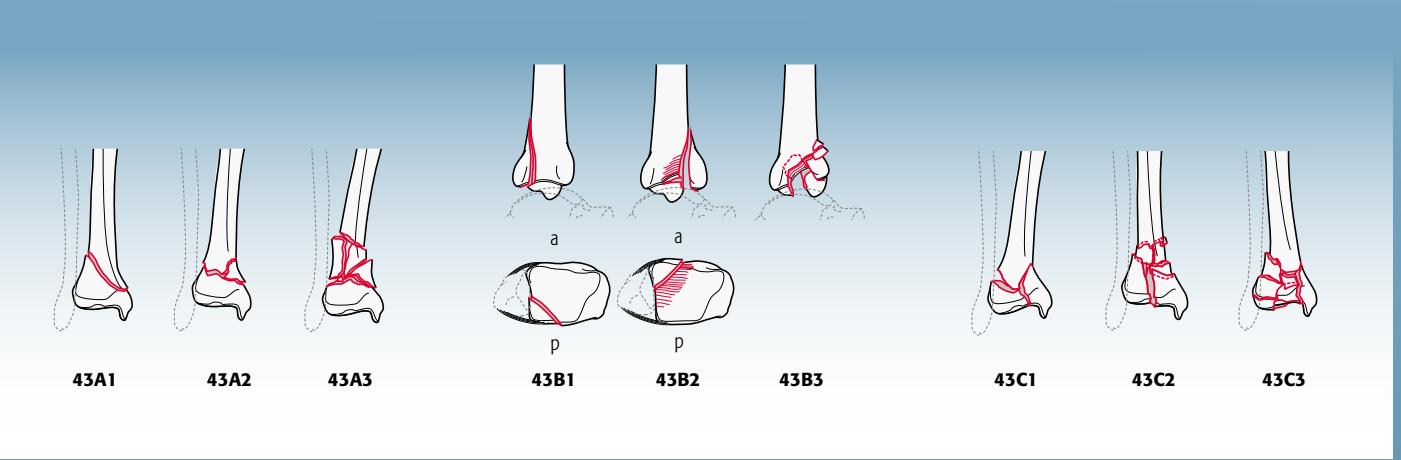

### 43 Distal end segment

#### 43A Extraarticular

- 43A1 Simple
- 43A2 Wedge
- 43A3 Multifragmentary

#### 43B Partial articular

- 43B1 Split
- 43B2 Split depression
- 43B3 Depression

#### 43C Complete articular

- 43C1 Simple articular, simple metaphyseal
- 43C2 Simple articular, multifragmentary metaphyseal
- 43C3 Multifragmentary articular and multifragmentary metaphyseal

## Fibula

### 4F1 Proximal end segment

**4F1A\*** Simple

**4F1B\*** Multifragmentary



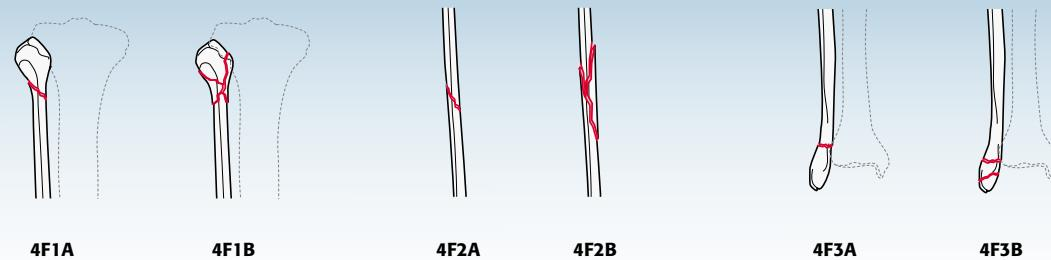

### 4F2 Diaphyseal segment

**4F2A\*** Simple

**4F2B\*** Wedge or multifragmentary

### 4F3 Distal end segment

**4F3A** Simple

**4F3B** Wedge or multifragmentary

\* Qualifications:

4F1: n Extraarticular, o Intraarticular

4F2: a Proximal 1/3, b Middle 1/3, c Distal 1/3

## Malleolar segment



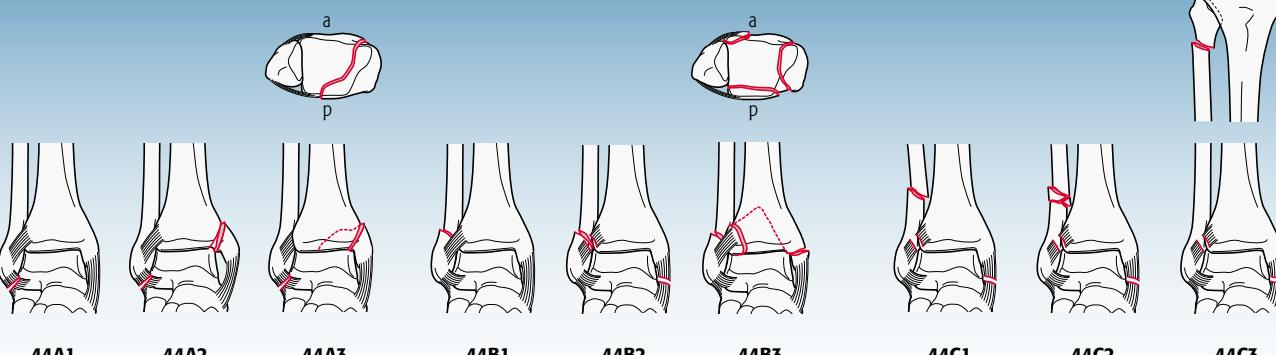

### 44A Infrasyndesmotic fibula injury

44A1 Isolated fibula injury

44A2 With medial malleolar fracture

44A3 With posteromedial fracture

### 44B Transsyndesmotic fibula fracture

44B1 Simple fibula fracture

44B2 With medial injury

44B3 With medial injury and fracture of the posterolateral rim  
(Volkmann's fragment)

### 44C Suprasyndesmotic fibula fracture

44C1 Simple diaphyseal fibula fracture

44C2 Wedge or multifragmentary diaphyseal fibula fracture

44C3 Proximal fibula injury

## Coding—bone and location



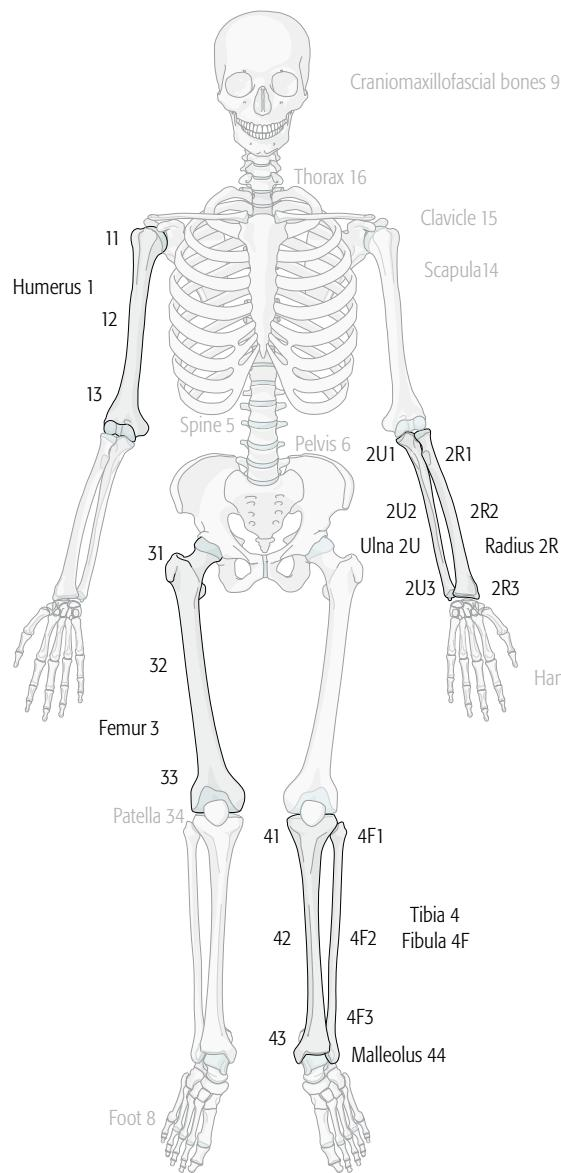

## Alphanumeric structure of the AO/OTA classification

### Diagnosis

X-rays, CT scan, MRI as required, operative findings

### Localization      Morphology

Bone      Location      Type      Group      Subgroup      (Qualifications)      [Universal modifiers]

For further information about refined coding of the morphology of the fracture to subgroup level and applying universal modifiers and qualifications, please consult the *Journal of Orthopaedic Trauma*, 2018 Supplement 1, available online.



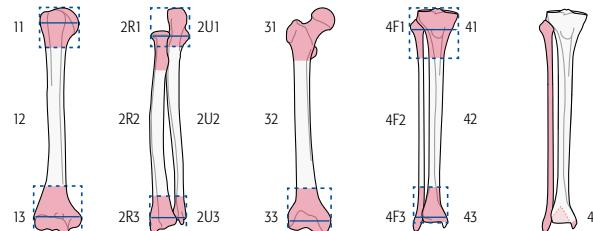

The anatomical location of the fracture is designated by two numbers: one for the bone and one for its segment. The tibia is an exception with the malleoli representing a fourth segment (44). The proximal and the distal segments of long bones are defined by a square whose sides have the same length as the widest part of the epiphysis (exception: 31).

# Definitions of fracture types for long-bone fractures in adults

Segment	Type	A	B	C	
Proximal					
1					
	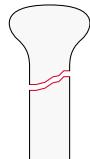 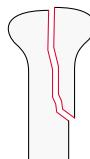 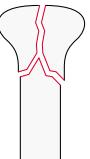 Extraarticular	Partial articular	Complete articular		
Diaphyseal					
2					
	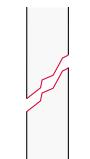 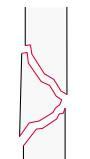 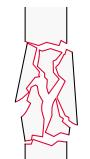 Simple	Wedge	Multifragmentary		
Distal					
3					
	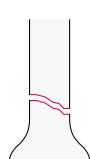 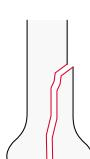 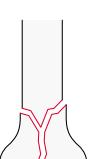 Extraarticular	Partial articular	Complete articular		

**Extraarticular**—type A, when the fracture does not involve the joint surface.

**Partial articular**—type B, when the fracture involves one part of the articular surface while the remainder of the joint remains attached to the metaphysis and diaphysis.

**Complete articular**—type C, when the fracture has disrupted the joint surface, which is completely separated from the diaphysis.

**Simple**—type A, fracture with a single circumferential fracture.

**Wedge**—type B, fracture with one or more intermediate fragments. After reduction there is some cortical contact between the main proximal and distal fragments.

**Multifragmentary**—type C, with one or more intermediate fragments. After reduction there is no contact between the main proximal and distal fragments.

# Describing the fracture morphology—types of end-segment fractures

Type	Group			Steps in identifying end-segment fractures
	1	2	3	
Extraarticular <b>A</b>				
	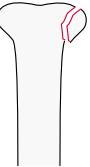 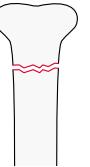 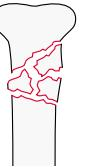 Avulsion	Simple	Multifragmentary	
Partial articular <b>B</b>				
	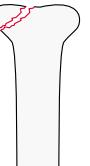 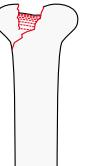 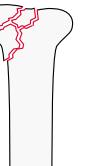 Simple	Split depression	Fragmentary	
Complete articular <b>C</b>				
	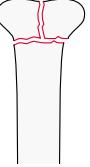 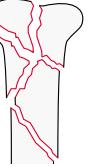 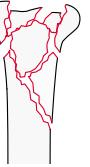 Simple articular, simple metaphyseal	Split depression, multifragmentary metaphyseal	Multifragmentary articular, multifragmentary metaphyseal	

Step	Question	Answer
1	What is the bone?	Specific bone number, see skeleton
2	At which end is the fracture located?	Proximal (1) Distal (3)
3	Type: Does the fracture enter the joint surface?	No—extraarticular (A), go to step 5 Yes—articular (B or C), go to step 4
4a	Type: If articular, is it partial (part of joint attached to metaphysis)?	Yes (type B), go to step 6
4b	Type: If articular, is it complete (no part of joint attached to metaphysis)?	Yes (type C), go to step 7
5	Group: If extraarticular (A), what is the fracture pattern?	Avulsion (1) Simple (2) Wedge or multifragmentary (3)
6	Group: If partial articular (B), what is the fracture pattern?	Simple (1) Split and/or depression (2) Fragmentary (3)
7	Group: If complete articular (C), what is the articular fracture pattern?	Simple (1) Multifragmentary (2 and 3)
8	Add qualifications and/or universal modifiers	

# Describing the fracture morphology—types of diaphyseal fractures

Type

	Group			Steps in identifying diaphyseal fractures
	1	2	3	
Simple <b>A</b>				1 What is the bone? Specific bone number, see skeleton
	Spiral	Oblique	Transverse	2 Is the fracture at the end or middle segment? Middle-diaphyseal segment (2)
				3 What is the type? Simple (A) Wedge (B) Multifragmentary (C)
Wedge <b>B</b>				4a Group: If simple (A), what is the fracture pattern? Spiral (1) Oblique (2) Transverse (3)
		Intact	Fragmentary	4b Group: If wedge (B), what is the fracture pattern? Intact (2) Fragmentary (3)
				4c Group: If multifragmentary (C), what is the fracture pattern? Intact segmental (2) Fragmentary segmental (3)
Multifragmentary <b>C</b>				5 Add qualifications and/or universal modifiers
		Intact segmental	Fragmentary segmental	

# Universal modifiers

**The universal modifiers are descriptive terms of fracture morphology, displacement, associated injury, or location that are generalizable to most fractures. They provide details that are optional for users.**

- Universal modifiers may be added to the end of the fracture code within square brackets, eg, [1].
- Multiple universal modifiers may be contained within the same set of square brackets and separated by a comma.

## Example

A proximal humeral fracture dislocation with displacement, anterior dislocation, cartilage injury, and osteopenia:  
11A1.2[2,5a,8e,9]



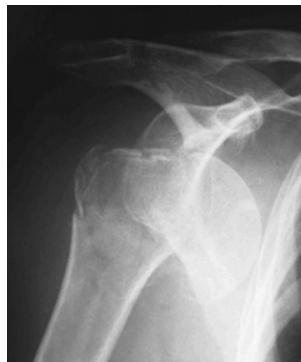

## List of universal modifiers

<b>1</b>	<b>Nondisplaced</b>
<b>2</b>	<b>Displaced</b>
<b>3</b>	<b>Impaction</b> 3a Articular 3b Metaphyseal
<b>4</b>	<b>No impaction</b>
<b>5</b>	<b>Dislocation</b> 5a Anterior (volar, palmar, plantar) 5b Posterior (dorsal) 5c Medial (ulnar) 5d Lateral (radial) 5e Inferior (with hip is also obturator) 5f Multidirectional
<b>6</b>	<b>Subluxation/ligamentous instability</b> 6a Anterior (volar, palmar, plantar) 6b Posterior (dorsal) 6c Medial (ulnar) 6d Lateral (radial) 6e Inferior (with hip is also obturator) 6f Multidirectional
<b>7</b>	<b>Diaphyseal extension</b>
<b>8</b>	<b>Articular cartilage injury*</b> 8a ICRS Grade 0 Normal 8b ICRS Grade 1 Superficial indentation (A) and/or superficial fissures and cracks (B) 8c ICRS Grade 2 Abnormal lesions extending down to 50% of cartilage depth 8d ICRS Grade 3 Severely abnormal with defects extending down >50% of cartilage depth (A); down to calcified layer (B); down to subchondral bone but not through (C); blisters included (D) 8e ICRS Grade 4 Severely abnormal cartilage loss through subchondral bone
<b>9</b>	<b>Poor bone quality</b>
<b>10</b>	<b>Replantation</b>
<b>11</b>	<b>Amputation associated with a fracture</b>
<b>12</b>	<b>Associated with a nonarthroplasty implant</b>
<b>13</b>	<b>Spiral type fracture</b>
<b>14</b>	<b>Bending type fracture</b>

\*This grading system is used with the permission of the International Cartilage Repair Society (ICRS).

**Qualifications are descriptive terms of fracture morphology or location that are specific to each fracture.**

- Qualifications are represented with lower-case letters to differentiate them from the fracture type (which is always an upper-case letter).
- They are optional and applied to the fracture code where the asterisk is located as a lower-case letter within rounded brackets. More than one qualification can be applied, separated by a comma.
- The majority of qualifications are applied at subtype level.

**Example**

Femur, diaphyseal segment,  
simple, transverse fracture (< 30°)

**32A3(b)**

- \* Qualifications
- a Proximal 1/3
- b Middle 1/3**
- c Distal



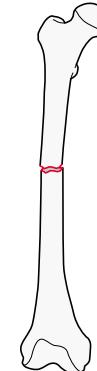

**Meinberg E, Agel J, Roberts C, et al.** Fracture and Dislocation Classification Compendium—2018. *J Orthopaed Trauma*. 2018 Jan;32(Suppl 1).

## The revised AO/OTA Classification app

now available for iOS and Android mobile devices



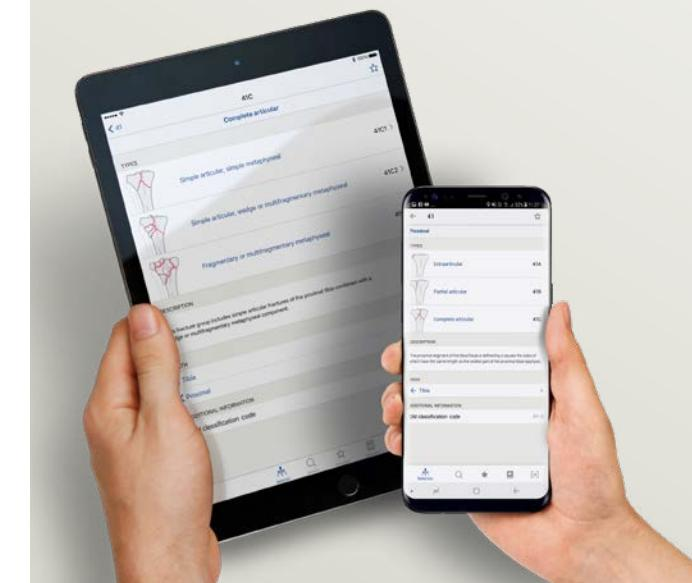

For further educational material about the classification and access to the complete Fracture and Dislocation Classification Compendium, please use the QR code.

